#### **OPEN ACCESS**



**CASE REPORT** 

Volume 2 Issue 2 (June 2015)

DOI: 10.5455/javar.2015.b75

# Surgical management of unilateral gangrenous mastitis in a doe: A case report

**Md. Samun Sarker**<sup>1</sup>, Zamila Bueaza Bupasha<sup>1</sup>, Md. Mizanur Rahman<sup>2</sup>, Sharmin Akter<sup>2</sup>, Abdul Mannan<sup>2</sup> and Md. Ahaduzzaman<sup>2</sup>,\*

## **ABSTRACT**

A case of gangrenous mastitis was surgically manageed in a cross breed doe aging 3.5 years and weighing 25 kg at SA Quadery Teaching Veterinary Hospital of Chittagong Veterinary and Animal **Sciences** University, Chittagong, Bangladesh. Confirmatory diagnosis of the case was done based on physical changes of udder, and identification of associated bacterial agents; two bacteria namely Staphylococcus aureus and Escherichia coli could be isolated from the milk sample. **Parenteral** administration combined antimicrobials of (Gentamycin + Sulphadimidine + Trimethoprim) and concurrent intra-mammary infusion of antimicrobials (Streptomycin + Penicillin) along with supportive treatments for 7 days could not save the quarter rather the condition deteriorated. After performing the antibiogram of the isolated bacteria, Ciprofloxacin was found to be sensitive. Mastectomy was done, and Ciprofloxacin (dosed at 10 mg/kg body weight) was given intramuscularly as antimicrobial, together with supportive medicine. The doe recovered without any complication after 7 days of post-treatment and management.

## Keywords

E. coli, Gangrenous mastitis, Mastectomy, S. aureus, Surgical management, Unilateral mastitis

#### ARTICLE HISTORY

Received: 11 February 2015, Accepted: 12 March 2015, **Revised**: 5 March 2015, **Published online**: 15 March 2015.

## INTRODUCTION

The term mastitis originated from the Greek words mastos (means breast) and itis (means inflammation of). The condition is characterized by a range of physical and chemical changes in the milk, and pathological changes in the glandular tissues of the udder (Radostits et al., 2007). Cases of mastitis can be divided into clinical and subclinical categories (White, 2007). Mastitis is considered as one of the most important diseases of domestic animals that are caused by multiple etiologic agents. However, Staphylococcus aureus is considered as the most common causal agent of goat mastitis, which is followed by a minor occurrence of mastitis by Pasteurella haemolytica, Escherichia coli, Clostridium perfringens, Streptococcus, Pseudomonas and Nocardia genera (Olechnowicz and Jaśkowski, 2014). On the other hand, several risk factors for instance milker and the process of milking, management practice, feeding, number of days not lactating, and number of lactation per day, and geographical locality may influence the type and the frequency of isolation of organisms causing mastitis in animals (Gomes et al., 2014).

*S. aureus* can produce subclinical, chronic and acute type of mastitis. However, the organism increases more pathogenic potential to cause gangrenous mastitis as compared to other types of mastitis (Peton and Le Loir, 2014). In severe cases of mastitis caused by similar virulent strains of organisms, thrombosis in the mammary vessels occurs resulting in infarction, and occurrence of gangrene. Additional losses associated with the cost of treatment and culling of does due to

<sup>&</sup>lt;sup>1</sup>Department of Microbiology and Veterinary Public Health, Chittagong Veterinary & Animal Sciences University (CVASU), Bangladesh;

<sup>&</sup>lt;sup>2</sup>Department of Medicine and Surgery, Chittagong Veterinary & Animal Sciences University (CVASU), Bangladesh.

<sup>\*</sup>Corresponding author's e-mail: <u>zaman.cvasu@gmail.com</u>

permanent damage of the udder. Yet gangrenous mastitis is one of the most difficult forms of mastitis to be managed clinically whereas in very severe cases, the gangrene may lead to toxemia and loss of animal life (Ribeiro et al., 2007). Diagnosis of mastitis is a cumbersome task and can be done by California Mastitis Test and Somatic Cell Counts. Besides, bacteriological isolation and PCR identification can be done (Paterna et al., 2014). The importance of diagnosis and treatment of mastitis in small ruminants is undoubtedly important for economic, aesthetic and welfare points of view. This clinical case report describes the surgical management of unilateral gangrenous mastitis in a doe caused by *S. aureus* and *E. coli* mixed infection.

#### **CASE HISTORY**

A 3.5 years old 25 kg body weight, cross breed (Black Bengal × Jamuna Pari) lactating doe was admitted to the SA Quadery Teaching Veterinary Hospital (SAQTVH) of Chittagong Veterinary and Animal Sciences University, Chittagong, Bangladesh with a history of the doe was anorexic and reduced milk output for two weeks.

## PHYSICAL EXAMINATION

Examination of the doe revealed as rectal temperature 104°F, heart rate 80/min, respiratory rate 28/min, and slightly pale mucous membranes. The right quarter of the doe had swelling of 6.5 cm in diameter, and was cold upon touch. The milk from the affected quarter was red in color, and the skin of the quarter was indurate with reddish-black discoloration (**Figure 1**).

#### LABORATORY DIAGNOSIS

Biochemical examination of blood showed that serum calcium and phosphorus levels were 8.85 mg/dL and 7.95 mg/dL, respectively, and other parameters were remained within physiological range. Subsequently, isolation of the associated organism was done after growing on blood agar, MacConky and Mannitol salt agar, as described by Chandrasekaran et al. (2014). Finally, E. coli and S. aureus were identified based on morphology colony and biochemical analysis. Antibiotic sensitity test was performed using commonly used antibiotic discs, as per the procedure described by Begum et al. (2007). In antimicrobial sensitivity test, only Ciprofloxacin was found to be highly sensitive, whereas Gentamicin and Oxytetracycline were shown moderate sensitivity.

#### THERAPEUTICS & MANAGEMENT

Combined preparation of Gentamycin, Sulfadimidine and Trimethoprim (Inj. Gentasone plus®, 10 mL vial) dosed at 2.5 mL were administered intramuscularly daily for 7 days. As well as intra-mammary infusion with Penicillin and Streptomycin combination (Inj. SP-Vet® 0.5 gm vial) dosed at 2 mL was administered for 7 days. As a supportive treatment, Inj. Calcium-Jayson® (Calcium gluconate 10% w/v solution) dosed at 5 mL/day intramuscularly for 3 days and Inj. Aminovit plus Vet® (Preparation of Vitamin, mineral and amino acid, Vial-20 mL) dosed at 2 mL were administered intramuscularly for 5 days. There were no positive outcome from the medicinal management of the case, and we decided for unilateral mastectomy to save the life of the doe.

#### **SURGICAL PROCEDURE**

The doe was controlled by left lateral recumbency with high epidural (last sacral and first coccygeal vertebrae) anesthesia using 2% solution of Lidocaine HCl dosed at 4 mL (Inj. Jasocaine® 2%, 50 mL vial). Ring block was also done locally with 2% Lidocaine dosed at 20 mL. Antiseptic washing was done properly. About 6-7 cm skin incision at the border of the affected right quarter was performed. Pudental artery was crashed by artery forceps and ligated using catgut to stop bleeding and subsequently bleeding from other minor mammary vessels was managed with the help of electric cauterizer. Then affected quarter was removed and the area was sprayed by 0.5% Metronidazole saline to protect the secondary bacterial infection. Finally, after mastectomy, skin was closed with proper apposition and the skin tension was normal, and it was confirmed that there was no more gangrenous or dead tissue inside the suture (silk) (Figure 2).

#### POST OPERATIVE CARES

As post-operative care, Ciprofloxacin (Inj. Cipo-A vet®, 30 mL vial, 10%) dosed at 10 mg/kg body weight (bwt) based on culture sensitivity test, Ketoprofen (Inj. Keto vet, 10 mL vial, 10%) dosed at 3.3 mg/kg bwt and Pheneramine meleate (Inj. Astavet, 10 mL vial, 22.75 mg/mL) dosed at 1 mg/kg bwt were administered intramuscularly for seven days.

# **DISCUSSION**

Gangrenous mastitis is a per-acute form of mastitis, characterized by necrosis of the udder tissue, caused by alpha-toxins (Smith and Sherman, 2009). In goats, mastitis is considered as a severe clinical outcome of

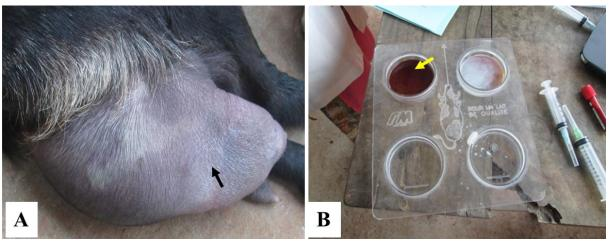

Figure 1: (A) Changes in udder in the early stage of gangrenous mastitis. Black colored arrow indicates reddish to black discoloration of skin. (B) Red color milk from the affected quarter (left) and normal milk with negative California mastitis test result (right).

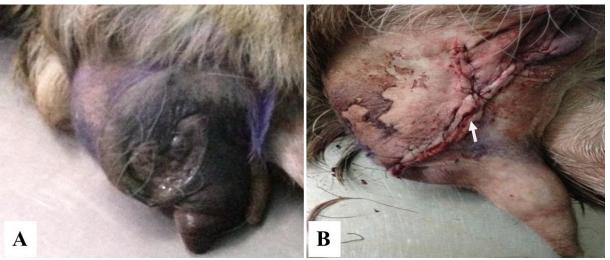

Figure 2: (A) udder before surgery having black discoloration and sloughing of tissue leaving an open wound. (B) After surgery (Mastectomy) of right quarter; arrow indicates the skin suture.

inflammatory process in mammary glands. Evolution of the process is characterized by discolored (blueblackish or blue-greenish) and cold udder, development of abscess with a demarcation line of the affected tissue, and draining pus (Ribeiro et al., 2007); similar findings were observed in our study. In a study, Vautor et al. (2009) reported that mastitis occurred more frequently in ewes, and suffered from a severe unilateral attack of mastitis originated Staphylococcus. S. aureus is accused to cause subclinical mastitis, but also might cause acute clinical mastitis or gangrenous mastitis (Contreras et al., 2003). Etiological agent is crucial to determine the therapeutic regime. Combined infection by S. aureus, C. perfringens and E. coli in gangrenous mastitis in goats was reported in Brazil by Ribeiro et al. (2007). In another study, Pal et al. (2011) reported six clinical cases of gangrenous mastitis in goats caused by E. coli alone or mixed infection with S. aureus; these were in line with our

findings. In general, antibiotics are not always effective as they do not able to enter into the infected tissues sufficiently following the development of gangrene process (Davis, 2014), but treatment with antibiotics is necessary based on CS test to prevent the septicemia. Furthermore, surgical removal of the dead and dying tissue is an immediate management option (Davis, 2014). Surgical treatment of the gangrenous mastitis in this case was in accordance with several other case reports (Ribeiro et al., 2007; Yeshwantkumar and Nirmala, 2008; Pal et al., 2011).

## CONCLUSION

The prognosis of gangrenous mastitis in goat is not favorable as septicemia may develop. Success depends on early treatment with appropriate antibiotics based on culture sensitivity test and proper supportive therapy. Surgery may be the alternative option to save

the animal, but milk production might be lost partially or completely.

#### **ACKNOWLEDGEMENT**

The author would like to acknowledge the animal owner, the stuffs of the Department of Physiology, Biochemistry & Pharmacology and Department of Microbiology, CVASU, Bangladesh for their cordial supports during the work.

#### **REFERENCES**

- Begum HA, Uddin MS, Islam MJ, Nazir KHMNH, Islam MA, Rahman MT (2007). Detection of biofilm producing coagulase positive Staphylococcus aureus from bovine mastitis, their pigment production, hemolytic activity and antibiotic sensitivity pattern. Journal of Bangladesh Society for Agricultural Science and Technology, 4: 97-100.
- Chandrasekaran D, Venkatesan P, Tirumurugaan KG, Gowri B, Subapriya S, Thirunavukkarasu S (2014) Sub-acute mastitis associated with Methicillin Resistant Staphylococcus aureus in a cow: A case report. Journal of Advanced Veterinary and Animal Research, 1: 235-237.
- Contreras AC, Luengo A, Sanchez, Corrales JC (2003). The role of intramammary pathogens in dairy goats. Livestock Production Science, 79: 273-283.
- Davis CP (2014). Gangrene. http://www.medicinenet.com/gangrene/page4.htm. Accessed on January 2015.
- Gomes V, Matazo MP, da Costa e Silva CP, Baldacim VAP, Novo SMF, Baccili CC, Benites NR (2014). Etiology and risk factors for mammary infection of dairy goat from São Paulo State. Semina: Ciências Agrárias (Londrina), 35: 2551-2561.

- Olechnowicz J, Jaśkowski JM (2014). Mastitis in small ruminants. Medycyna Weterynaryjna, 70: 67-72.
- Pal B, Wadhwa DR, Mandial RK, Sharma M (2011). Acute and per-acute gangrenous mastitis in goats and its management. Intas Polivet, 12: 63-64.
- Paterna A, Contreras A, Gómez-Martín A, Amores J, Tatay-Dualde J, Prats-van der Ham M, De la Fe C (2014). The diagnosis of mastitis and contagious agalactia in dairy goats. Small Ruminant Research, 121: 36-41.
- Peton V, Le Loir Y (2014). *Staphylococcus aureus* in veterinary medicine. Infection, Genetics and Evolution, 21: 602-615.
- Radostits OM, Gray CC, Hinchcliff KW, Constable PD (2007). Mastitis in veterinary medicine. A text book of the disease of Cattle, Horse, Sheep, Pigs and Goats, 10th Edn. Spain: Sounder; pp 673-749.
- Ribeiro MG, Lara GHB, Bicudo SD, Souza AVG, Salerno T, Siqueira AK, Geraldo JS (2007). An unusual gangrenous goat mastitis caused by *Staphylococcus aureus*, *Clostridium perfringens* and *Escherichia coli* co-infection. Brazilian Journal of Veterinary and Animal Science, 59: 810-812.
- Smith MC, Sherman DM (2009). Mammary gland and milk production in goat medicine, 2nd ed. Wiley Blackwell, Ames, Iowa; pp 647-689.
- Vautor E, Cockfield J, Le Marechal C, Le Loir Y, Chevalier M, Robinson DA, Lindsay J (2009). Difference in virulence between Staphylococcus aureus isolates causing gangrenous mastitis versus subclinical mastitis in a dairy sheep flock. Veterinary Research, 40: 1-11.
- White E (2007). Prevalence of mastitis in small ruminants and the effect of mastitis on small ruminant production. NMC Annual Meeting Proceedings; pp 119-127.
- Yeshwantkumar C, Nirmala GC (2008). Surgical management of gangrenous mastitis in a pregnant goat. Veterinary World, 1: 250.

\*\*\*\*

