Case Report

Multiple giant pilar cysts of scalp: A case report

A Allam Chowdhury¹, Kazi shameemus salam², Tuhin sultana³, AS Ahmed Amin⁴, Pran Gopal Datta⁴

Abstract:

A rare case of multiple giant pilar cysts on scalp. Negligency by patients, delay in treatment causing enormous size of cysts. Local excision is the modality of treatment. Malignant transformation is rare.

Key words: Pilar, trichilemmal cyst, Tumour.

Introduction:

Skin tumours are usually encountered in day to day surgical practice. The pathology vary forrm benign to malignant one but very often cutaneous lesions are encountered. Multiple giant pilar cysts of Scalp are uncommon entity negligence of patient. Sometimes leads to multiple giant pilar cysts formation rarely encountered. Malignant change in proliferating giant pilar cysts is a rare event.¹

Case Report:

A 55-year-old lady presented with multiple painless swelling on scalp of 14 years

duration. The swelling in creased progressively in size and there was no positive history of trauma or infection. No abnormality was found in general and systematic examination. Local examination of swelling revealed largest one is $8 \times 7 \times 2.5$ cm in dimensions, non tender, fixed to skin but freely mobile from underlying structures. No cervical lymphadenopathy was present. Excision of these giant pillar cysts was done. Histopathological study confirmed the diagnosis of pilar cyst.

- Assistant Professor, Dept. of Otolaryngology-Head & Neck Surgery, BSMMU, Dhaka, Bangladesh
- OSD, DG Health, Deputed to Dept. of Otolaryngology-Head Neck Surgery, BSMMU, Dhaka, Bangladesh
- Assistant Professor, Dept. of Clinical Pathology, BSMMU, Dhaka, Bangladesh
- Professor, Dept. of Otolaryngology-Head & Neck Surgery, BSMMU, Dhaka, Bangladesh

Address of Correspondence: Dr. A. Allam Chowdhury, Assistant Professor, Dept. of Otolaryngology-Head and Neck Surgery, BSMMU, Dhaka, Bangladesh

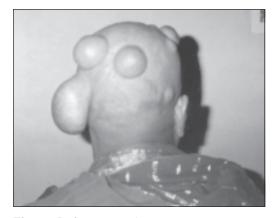

Fig.-1: Before operation

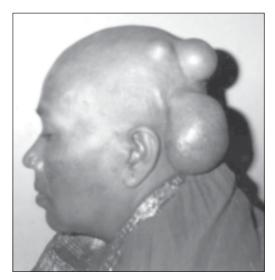

Fig -2: Before operation

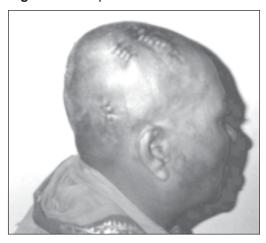

Fig-.3: After operation

Discussion:

Pilar cysts are predominantly solid in appearance and pushing border lined by squamous epithelium and contain homogeneous keratinized material. Pilar cyst also known as trichilemmal cysts affect scalp of elderly women.² Even though proliferating trichilemmal tumours can occur in various body regions such as arm, wrist, trunk, leg, vulva & hand.³ 80% are in the head and neck regions. It has been suggested that these tumours form a continuum from benign

neoplasm to malignancy and that malignancy develops in a sequences as follows.⁴

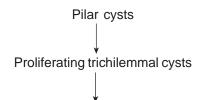

Carcinoma in proliferating trichilemmal cyst

Proliferating trichilemmal cyst can be regarded as a neoplastic entity rather than a lymphoblastic one.⁵

Conclusion:

This case shows multiple cysts at different development stages present for 14 years. Delay in treatment caused enormous size of cyst. Treatment is excision of cyst. It tends to support a common cellular origin.

References:

- 1. Mehregan AH. Lee KC. Malignant proliferating trichilemmal tumours. Report of three cascs. J. Dermatol Surg Oncol 1987; 13(12): 1339-42.
- Lever WF. Schaumburg Lever Geds. Tumors of the epidermal appendages, Histopathology of the skin. London, JB Lippincott company. 1990. P.589-9.
- Leoppard BJ, Sandcrson KV. The natural history of trichilemmal normal cysts Br. J Dermatol 1976; 94: 397-390.
- Rvitty GN, Richman PI. Haing JH. Malignant change is trichilemmal cysts: A study of cell proliferating and DNA content Histopathology 1992; 21(5): 465-8.
- 5. Shymala H. Feernandes. Malignant proliferating trichilemmal tumour. A case report. Malaysian J. Pathol 1999; 21(2): 117-121.