# Case Report

# A Very Rare Benign Giant Osteoma in Tempero-parietooccipital Region

Morshed MH<sup>1</sup>, Khan UKS<sup>2</sup>, Hoque S<sup>3</sup>, Roy T<sup>4</sup>, Raihan HA<sup>5</sup> Sarker AC<sup>6</sup>

Conflict of interest: None Funding Agency: was not funded by any institute or any group.

Contribution of Authors :

Principal Investigator – Dr. MD. Mahamudul Haque Morshed Data collection- Dr. Uzzal Kumar Shadhu Khan, Dr. Saiful Hoque Manuscript preparation- Dr. Titas Roy, Dr. Hafiz Asif Raihan Editorial formatting- Prof. Dr. Asit Chandra Sarker

Copyright: @2020bang.BJNS published by BSNS. This article is published under the creative commons CC-BY-NC license. This license permits use distribution (https://creativecommons.org/licences/by-nc/4-0//reproduction in any medium, provided the original work is properly cited and is not used for commercial purposes.

Received: 4 August 2019 Accept: 7 September 2019

#### **Abstract:**

Osteoma is a slow growing benign mesenchymal osteoblastic tumor formed by mature bone tissue. The most common site reported is the fronto-ethmoidal region and neighboring sinuses. Involvement of the temporal and occipital squama is extremely rare. Like giant osteomas in other locations of the skull, they can reach large volumes but are essentially benign and potentially curable by excision. The author present a case of giant osteoma in Temporo-Parieto-Occipital region in a teenage girl.

Key word: Osteoma, Tempero-parieto-occipital region, Giant

Bang. J Neurosurgery 2020; 9(2): 173-177

### Introduction

Osteomas in the parietal occipital and mastoid regions are exceptionally rare. Asymptomatic in most of the cases ,patients may present with esthetic issues or symptoms of external auditory obstruction<sup>1,4</sup>. Computed tomography is the gold standard for diagnosis [5]. The main aim of the radio imaging is to rule out invasion of the inner table of the calvarium and its intracranial extension of the lesion<sup>1</sup>. Complete

excision in the symptomatic and giant osteomas is the therapeutic goal<sup>4</sup>.

#### **Case Report**

A 18-year-old female from Mymensing, Bangladesh reported to the Neurosurgery OPD of Dhaka Medical Collage Hospital with aslowly progressive swelling on the right side of her head for more than 5 years. It was gradually increasing in size. There was no history of trauma, headache, hearing impairment, otorrhoea,

- 1. Dr. MD. Mahamudul Haque Morshed, Assistant Professor, Department of Neurosurgery, Shaheed Suhrawardy Medical College & Hospital, Dhaka.
- 2. Dr.Uzzal Kumer Sadhu Khan, Assistant Professor, DMCH, Dhaka.
- 3. Dr. Saiful Hoque, Registrar, Department of Neurosurgery, DMC
- 4. Dr. Titas Roy, Assistant Registrar, Department of Neurosurgery, DMC
- 5. Dr. Hafiz Asif Raihan, MBBS, Resident Phase-B, Department of Neurosurgery, DMC
- 6. Prof. Dr. Asit Chandra Sarker, Head of the Department of Neurosurgery, Dhaka Medical College(DMC).

Address of Correspondence: Dr. MD Mahmudul Haque Morshed, Department of Neurosurgery, Shaheed Suhrawardy Medical College & Hospital, Dhaka, Bangladesh. Cell-01921099992. Email-mahmudshimon@gmail.com

dizziness, vomiting, visual trouble, or neurological deficit or similar swellings elsewhere in her body. It slowly progressed in size over time. Once it attained a massive size, she and her family think for medical advice. There were no important past medical or surgical illnesses. Her bladder and bowel habits were normal.

On examination it was sessile bony growth which was bilobed and communicated to each other. The larger

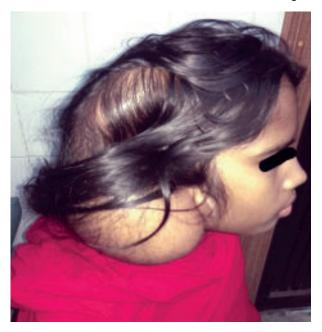

Fig.-1:

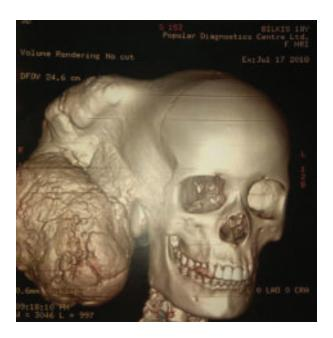

Fig.-2:

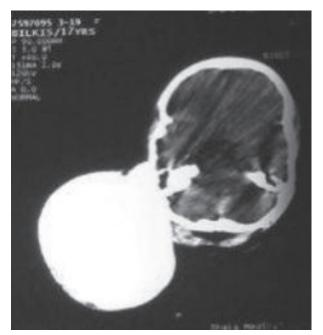

Fig.-3:

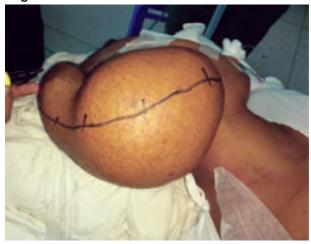

Fig.-4:

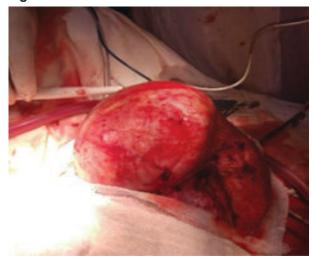

Fig.-5:

one is about 26×23×10cm in dimension and the small one is 13×9×5cm in dimension.Both of them are smooth, bony hard, and non-tender.The skin overlying the lesion was normal. The margin of the lesion was clearly demarcated.

Her CT scan with 3D reconstructions (Figure 2) head revealed a bony mass in the right parietal, right temporal and upper part of squamous part of the occipital bone with same measurement. It originated from the outer table of the skull with no evidence of destruction of the inner table or extension of the mass intracranially. Hence, a diagnosis ofosteoma was made.

Surgical excision was carried out for cosmetic purposes using Gigli saw and a small part bychisel. The osteoma was sessile not pedunculated. It was arising from the outer table. The bleeding from the base was controlled with the application of a bone wax. The mastoid air cells were tried not to violate and open. The inner table of the bone was removed to prevent recurrence. The gross specimen (Figure:6&7) was smooth, ivory white in appearance. We remove the osteoma by piece meal fashion. The largest one was about 17×15×8 cm in dimension(Figure 6). The histopathology report was osteoma composed of compact bone. The patient had csfotorrhoea which was treated by lumber drain with no recurrence in the 2-month follow-up.

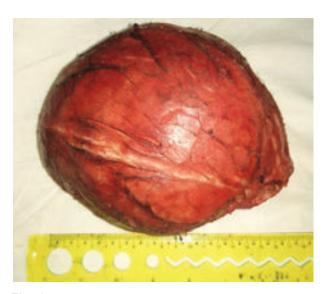

Fig.-6:

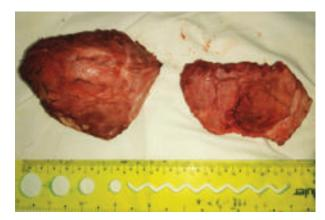

Fig.-7

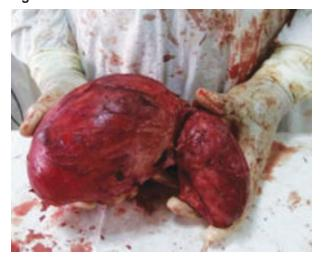

Fig.-8:

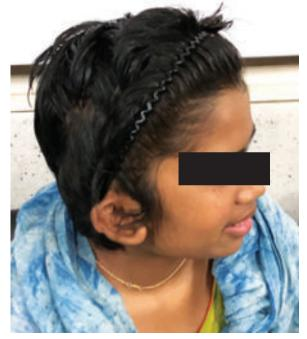

Fig.-9: Post-operative picture.

#### Discussion:

Osteomaisaslow growing benign mesenchymal osteoblastic tumor formed by mature bone tissue<sup>5</sup>. Stuart first defined osteoma as a benign, circumscribed, slow-growing bony tumour<sup>1</sup> of mastoid. Osteomas, constituting 0.1–1% of all benign skull tumors, are extremely rare<sup>6</sup>. The most common site reported is the frontoethmoidal region and neighboringsinuses. Involvementofthetemporal and occipital squama is extremely rare<sup>8</sup>. Most often they are localized on sutures. Osteomas largerthan 3

cm are termed giant osteomas9. They are also common in the frontoethmoidal region with above 40 cases reported in the literature 10,11. Only few cases of giant osteomas involving the occipital region<sup>2,3</sup>, posterior skull base<sup>12</sup>, and the atlas<sup>4</sup> have been reported in the literature so far. Etiology of the entity includes trauma, previous surgery, radiotherapy, chronic infection, and hormonal factors<sup>13</sup>. They may be a reliable marker for early detection of carriers of Gardner syndrome<sup>14</sup>. They are mostly asymptomatic, but they can present with deformity, swelling, pain, deafness, and chronic discharge<sup>15</sup>. The main clinical symptom is headache of varying intensity and quality, and in most cases not proportional to the size of the osteoma, which ranges from the size of a pepper bean to the size of a child's head. Computed tomography is the imaging modality of choice which demonstrates a rounded bony lesion on the mastoid outer cortex having distinctive margins with sessile or pedunculate base<sup>16,17</sup>.

The main differential diagnosis includes osteosarcoma, osteoblastic metastasis, isolated eosinophilic granuloma, ossifying fibroma, Paget's disease, giant cell tumor, osteoid osteoma, hemangioma, calcified meningioma, and monostotic fibrous dysplasia<sup>5,18–21</sup>. However, edges of these lesions are generally less distinct compared to the osteomas.

Osteomas are resected only if they are symptomatic or else for cosmetic reasons. Surgery is indicated in cases of deafness, discharge, dizziness and headache.2 The surgical target must be outlining normal cortical bone all around the lesion. Because these lesions are limited to the external cortex, finding a plane of cleavage between the osteoma and normal bone is not difficult<sup>22</sup>. If mastoid air cells are exposed, a cortical mastoidectomy should be done [23]. Partial excision is justified if there is an extension to either facial nerve, bony labyrinth, or the fallopian canal<sup>24</sup>,

<sup>25</sup>. In such invasive scenario, damage to the facial nerve, tearing of the sigmoid sinus, and postoperative auricular discharge may complicate the postoperative course<sup>13</sup>.

Histologically, osteomas are composed of well-differentiated, mature bone characterized by dense lamellae with organized Haversian canals. Histologically, there are three different subtypes: compact, spongiotic, and mixed<sup>25</sup>.

The prognosis of the osteoma may be considered the best in terms of cosmetic and curative aspects provided complete excision is undertaken. Malignant transformation has not been reported yet<sup>24</sup>. The recurrence is also uncommon as only two cases have been reported so far<sup>26</sup>.

In young patients with skull osteomas, complete workup needs to be done to rule out Gardner syndrome by screening for the concurrent presence of intestinal polyps, soft tissue tumors, and dental abnormalities<sup>27</sup>.

#### Conclusion

Giant occipital osteomas have been rarely reported in the literature. Like giant osteomas in other locations of the skull, they can reach large volumes but are essentially benign and potentially curable by excision. Proper assessment of its extension especially when it is in the vicinity of the mastoid and the suboccipital regions is imperative to providing complete excision and limiting postoperative complications.

#### Consent

Both written and verbal consent for publication of images and clinical data related to this case were sought and obtained from the guardian of the patient.

## **Competing Interests**

The authors declare that there are no competing interests

# **Authors' Contributions**

Professor Dr.Asit Chandra Sarker reviewed the literature, designed the study, formatted the paper, revised ,editedandapprovedthefinalformat.

#### References

- Stuart EA. Osteoma of the mastoid- report of a case with investigations of the constitutional background. Arch Otolaryngol 1940;31:838.
- Meher R., Gupta B., Singh I., Raj A. Osteoma of occipital bone. *Indian Journal of Surgery*. 2004;66(6):365–367.

- De Praeter M. P., Dua G. F., Seynaeve P. C., Vermeersch D. G., Klaes R. L. Occipital pain in osteoid osteoma of the atlas. A report of two cases. *Spine*. 1999;24(9):912–914. doi: 10.1097/00007632-199905010-00014. [PubMed] [CrossRef]
- Ahmadi M. S., Ahmadi M., Dehghan A. Osteoid osteoma presenting as a painful solitary skull lesion: a case report. *Iranian Journal of Otorhinolaryngology*. 2014;26(75):115– 118. [PMC free article] [PubMed]
- Park S. J., Kim Y. H. A case of giant osteoma developed from the mastoid cortical bone. Korean Journal of Audiology. 2012;16(2):95–98. doi: 10.7874/ kja.2012.16.2.95. [PMC free article] [PubMed] [CrossRef]
- Carlos U. P., de carvalho R. W. F., de Almeida A. M. G., Rafaela N. D. Mastoid osteoma. Consideration on two cases and literature review. *International Archives of Otorhinolaryngology*. 2009;13:350–353.
- Sente M., Topolac R., Pei-Gavran K., Aleksov G. Frontal sinus osteoma as a cause of purulent meningitis. Medicinskipregled. 1999;52(3–5):169–172. [PubMed]
- Izci Y. Management of the large cranial osteoma: experience with 13 adult patients. *ActaNeurochirurgica*. 2005;147(11):1151–1155. doi: 10.1007/s00701-005-0605-4. [PubMed] [CrossRef]
- Cheng K.-J., Wang S.-Q., Lin L. Giant osteomas of the ethmoid and frontal sinuses: clinical characteristics and review of the literature. *Oncology Letters*. 2013;5(5):1724–1730. doi: 10.3892/ol.2013.1239. [PMC free article] [PubMed] [CrossRef]
- Vishwakarma R., Joseph S. T., Patel K. B., Sharma A. Giant frontal osteoma: case report with review of literature. *Indian Journal of Otolaryngology and Head & Neck Surgery*. 2011;63(supplement 1):122–126. doi: 10.1007/s12070-011-0170-5. [PMC free article] [PubMed] [CrossRef]
- Layadi F., Aniba K., Lmejjati M., AïtElqadi A., AïtBenali S. Giant osteoid osteoma of the posterior skull base. A case report and literature review. *Neurochirurgie*. 2006;52(2-3, part 1):128–132. doi: 10.1016/s0028-3770(06)71208-5. [PubMed] [CrossRef]
- Das A. K., Kashyap R. C. Osteoma of the mastoid bone a case report. *Medical Journal Armed Forces India*. 2005;61(1):86–87. doi: 10.1016/s0377-1237(05)80131-5. [PMC free article] [PubMed] [CrossRef]
- Panjwani S., Bagewadi A., Keluskar V., Arora S. Gardner's syndrome. *Journal of Clinical Imaging Science*. 2011;1, article 65 doi: 10.4103/2156-7514.92187. [PMC free article] [PubMed] [CrossRef]
- Guérin N., Chauveau E., Julien M., Dumont J. M., Merignargues G. Osteoma of the mastoid bone: report of two cases. Revue de LaryngologieOtologieRhinologie. 1996;117(2):127–132. [PubMed]

- Gungor A., Cincik H., Poyrazoglu E., Saglam O., Candan H. Mastoid osteomas: report of two cases. *Otology and Neurotology*. 2004;25(2):95–97. doi: 10.1097/00129492-200403000-00002. [PubMed] [CrossRef]
- El Fakiri M., El Bakkouri W., Halimi C., Aït Mansour A., Ayache D. Mastoid osteoma: report of two cases. European Annals of Otorhinolaryngology, Head and Neck Diseases. 2011;128(5):266–268. doi: 10.1016/ j.anorl.2011.03.001. [PubMed] [CrossRef]
- Greenspan A. Benign bone-forming lesions: osteoma, osteoid osteoma, and osteoblastoma: clinical, imaging, pathologic, and differential considerations. Skeletal Radiology. 1993;22(7):485–500. [PubMed]
- Güngör A., Cincik H., Poyrazoglu E., Saglam O., Candan H. Mastoid osteomas: report of two cases. *Otology and Neurotology*. 2004;25(2):95–97. doi: 10.1097/00129492-200403000-00002. [PubMed] [CrossRef]
- Kieffer A. S., Long D. M., Chou N. S., King G. A., Cacayorin E. D. Tumors of the skull. In: Youmans J. R., editor. Neurological Surgery. Philadelphia, Pa, USA: WB Saunders; 1990. pp. 3599–3601.
- Mehta J. S., Sharr M. M., Penney C. C. Unusual radiological appearance of a skull osteoma. *British Journal of Neurosurgery*. 1999;13(3):332–334. doi: 10.1080/ 02688699943808. [PubMed] [CrossRef]
- Pereira C. U., Leão J. D. B. C., Silva A. D., Sousa P. R. M., Soares W. G. P., Santos M. B. O. Osteoma craniano. Consideraçõessobreoitocasos. *ArquivosBrasileiros de Neurocirurgia*. 2000;19(4):170–173.
- Denia A., Perez F., Canalis R. R., Graham M. D. Extracanalicular osteomas of the temporal bone. *Archives of Otolaryngology*. 1979;105(12):706–709. doi: 10.1001/archotol.1979.00790240020005. [PubMed] [CrossRef]
- Probst L. E., Shankar L., Fox R. Osteoma of the mastoid bone. *Journal of Otolaryngology*. 1991;20(3):228–230. [PubMed]
- Ben-Yaakov A., Wohlgelernter J., Gross M. Osteoma of the lateral semicircular canal. *Acta Oto-Laryngologica*. 2006;126(9):1005–1007. doi: 10.1080/ 00016480500527292. [PubMed] [CrossRef]
- Birrell J. F. Osteoma of the mastoid. *Journal of the Royal College of Surgeons of Edinburgh*. 1978;23(5):305–309. [PubMed]
- Smud D., Augustin G., Kekez T., Kinda E., Majerovic M., Jelincic Z. Gardner's syndrome: genetic testing and colonoscopy are indicated in adolescents and young adults with cranial osteomas: a case report. World Journal of Gastroenterology. 2007;13(28):3900–3903. doi: 10.3748/ wjg.v13.i28.3900. [PMC free article] [PubMed] [CrossRef]
- Noterman J, Massager N, Vloeberghs M, Brotchi J. Monstrous skull osteomas in a probable Gardner's syndrome- case report. SurgNeurol 1998;49:302-4.