Case report:

Fatal Case of Chromobacterium violaceum Bacteraemia Nur Hafiza Muharam¹, Azura Hussin², Zakuan Zainy Deris³

<u>Abstract:</u>

Chromobacterium violaceum is rarely associated with human infection in tropical and subtropical regions. We report a fulminant fatal case of bacteremia in a 52-year-old lady, with underlying diabetes mellitus, who was presented with a month history of back swelling associated with fever, lethargy and poor oral intake. *C. violaceum* was isolated from blood and identify by standard biochemical test. However the patient's condition deteriorating rapidly and succumbed to death on the day of admission. In these regions, *C. violaceum* should be one of the differential causes of sepsis, especially if the patient presented with skin lesions and/or multiple organ abscesses with history of exposure to soil or stagnant water.

Keywords: Chromobacterium violaceum; septicaemia; diabetes mellitus

Bangladesh Journal of Medical Science Vol. 18 No. 02 April'19. Page : 434-436 DOI: https://doi.org/10.3329/bjms.v18i2.40722

Introduction:

Chromobacterium violaceum (*C. violaceum*) usually found in stagnant water and soil in the tropical and subtropical regions. Human infections caused by this organism are very rare. In general, *C. violaceum* infection typically starts with a localized skin infection after contact with stagnant water or soil and it can progress to fulminating septicemia, with necrotizing metastatic lesions and multiple abscesses. Although human infections caused by this organism are uncommon, it is noteworthy for clinicians to consider it as part of the differential diagnosis of sepsis associated with a history of exposure to stagnant water.

Case report

52-year-old Malay lady, was presented with a month history of back swelling associated with fever, lethargy and poor oral intake. She had underlying diabetes mellitus and hypertension, however defaulted treatment for almost 3 months. The swelling became progressively increase in size and was associated with pus discharge within one week prior to admission.

She was initially presented in district hospital, and upon admission, she was conscious but tachypnoeic, hypotensive (blood pressure 90/61 mmHg) and tachycardic (pulse rate 127 bpm). On examination, there was a large abscess at the posterior trunk extending from upper thoracic to lumbar region associated with foul smelly pus discharge.

Blood investigations showed leukocytosis (total white count: 16.7×10^{9} /L), anaemia (hemoglobin: 8.1 g/dL), with normal renal function and no metabolic acidosis. Intravenous amoxicillin clavulanate 1.2g was initiated and the patient was transferred to general hospital for further management. Upon arrival, her condition worsening. She became persistently hypotensive despite on inotropic support and succumbed to death on the day of admission.

Two sets of blood culture which was obtained from district and general hospital were sent to microbiology laboratory. Growth were detected from both culture

- Nur Hafiza Muharam, Department of Medical Microbiology and Parasitology, School of Medical Sciences, Universiti Sains Malaysia Health Campus, 16150 Kubang Kerian, Kelantan, Malaysia. Department of Pathology, Hospital Raja Perempuan Zainab II, 15586 Kota Bharu, Kelantan, Malaysia.
- 2. Azura Hussin, Department of Pathology, Hospital Raja Perempuan Zainab II, 15586 Kota Bharu, Kelantan, Malaysia.
- 3. Zakuan Zainy Deris, Department of Medical Microbiology and Parasitology, School of Medical Sciences. Universiti Sains Malaysia Health Campus, 16150 Kubang Kerian, Kelantan, Malaysia.

<u>Correspondence to:</u> Zakuan Zainy Deris, Department of Medical Microbiology and Parasitology, School of Medical Sciences, UniversitiSains Malaysia Health Campus,

16150 Kubang Kerian, Kelantan, Malaysia Email: zakuan@usm.my

following few hours of incubation and gram stain from the blood smear showed gram negative bacilli (Figure 1 A). The sample was inoculated on blood agar and Mac Conkey agar, and the following day of incubation, smooth, round, convex, with deep violet-pigmented colonies were noticed on all the plates (Figure 1 B and C). Triple sugar iron (TSI) showed alkaline slant, acid butt, with no gas production. The organisms are motile, biochemically negative for indole but positive catalase and oxidase (Figure 1 D). Based on the colony morphology and the biochemical reactions, the isolate was identified as *Chromobacterium violaceum*.

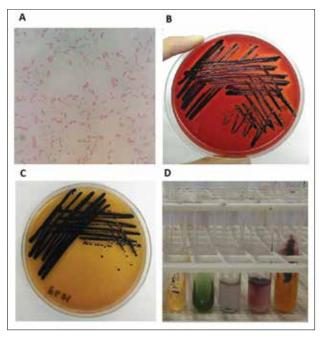

Figure 1: Identification of the organism. A. Gram stain of C. violaceum showed Gram negative bacilli. B. C. violaceumon blood agar with wide zone beta hemolysis. C. C. violaceumon MacConkey agar. D. Biochemical reaction of the organism. From right to left: triple sugar iron showed alkaline slant, acid butt with no H2S; motility positive; indole negative; citrate negative, urease negative.

Ethical Clearance:

This case report was submitted for publication after getting Ethical approval from the Ethics Committee of the School of Medical Sciences, UniversitiSains Malaysia Health Campus,

16150 Kubang Kerian, Kelantan, Malaysia.

Discussions

Infections of *C. violaceum* in humans are rare and most cases tend to progress rapidly with high mortality rates. First infection of *C. violaceum* was fatal septicemia in water buffaloes in Philippines which was reported by Wooley in 1905, while the first human infection was described by Lesslar JE in 1927 in Malaya, and reported in 1953¹.

Yang and Li (2011) in their review described four leading clinical manifestations among patients with *C.violaceum* infection, which were fever, sepsis, skin lesions, abdominal pain, and localized abscess. Liver was the most commonly involved organ with mortality achieved 53%². They also found that only 15% of them had comorbidities (such as chronic granulomatous disease, glucose-6-phosphatase deficiency, diabetes mellitus, leukemia, and renal failure), while 57% of them had predisposing factors (such as trauma, exposure to water or soil, or both). While most cases presented as skin lesions and localized abscess.

localized abscess, interestingly, there are report of *C. violaceum*-associated diarrhea³ and a fatal case *C. violaceum*bacteraemia associated with ruptured appendicitis⁴, where the probable route of exposure was suggested as from the ingestion of contaminated water. Case of urinary tract infection⁵ and a fatal case of pulmonary *C. violaceum* infection following aspiration of drain water also has been reported⁶.

C. violaceum infection can mimic melioidosis which is caused by *Burkholderia pseudomallei*. Both occurs in similar endemic regions and can present with fulminant life-threatening septicemia, multiple abscess formation in various organs and rapidly spreading soft tissue infections⁶. However, while most cases of melioidosis affect those with diabetes mellitus and other underlying immune compromised states⁷, only few of the reported cases of *C. violaceum* infections had underlying comorbidities².

C. violaceum is a motile, Gram negative, facultative anaerobic bacilli. It grows readily on simple nutrient media, including MacConkey agar, at $35-37^{\circ}$ C, with ability to produce violet pigment (violacein). On blood agar, it appears as wide zone of beta hemolysis surrounding the colony.In TSI, acid is formed without H₂S production, while the slant reaction is variable in TSI, depending on the strain. It is positive for catalase and oxidase reactions, but negative for indole, citrate and urease.

Most *C. violaceum* generally gives rise to pigmented colonies. However, non-pigmented strains have been reported, which can be wrongly identified as belonging to other genera of non-pigmented Gram-negative bacilli and may be regarded as contamination or non-pathogen⁸. Both of these strains, neverthelesshas not been shown to be statistically significant in term of disease severity, suggesting that pigmentation of *C. violaceum* is not related to its pathogenicity⁹.

Susceptibility testing results for *C. violaceum* varied in different clinical settings and there is no established zone diameter for resistance and susceptibility associated with minimum inhibitory concentration (MIC) breakpoint by Clinical and Laboratory Standards Institute (CLSI). Based on previous reported cases, *C. violaceum* was found to be extremely resistant to penicillins and cephalosporins and recent report showed an increased beta-lactamase activity in *C. violaceum*².

There are no standard guidelines for the treatment of *C. violaceum* infections. Fluoroquinolone and carbapenem, have demonstrated good activity against this microorganism². Study by Aldridge also found that ciprofloxacin was the most active drug to combat this strains¹⁰. Prompt surgical debridement of infected tissue is needed. Occult microabscess or hidden septic focus may persist in a patient's internal organs despite adequate treatment and may remain potentially fatal⁵. Therefore, an extended period of treatment and maintain a close follow-up procedures are necessary.

In conclusion, *C. violaceum* infection may become an emergent infection and represents a difficultto-treat entity, which demand special attention. A prompt and correct diagnosis, optimal antimicrobial therapy, and adequate therapeutic duration for *C. violaceum* infection are essential for the successful of therapy.

Conflict of interest

We declare that we have no conflict of interest.

Authors' Contributions:

Data gathering and idea owner of this study: Zakuan Zainy Deris, Nur Hafiza Muharam

Study design: Zakuan Zainy Deris, Nur Hafiza Muharam

Data gathering: , Zakuan Zainy Deris, Nur Hafiza Muharam, Azura Hussin

Writing and submitting manuscript: Zakuan Zainy Deris

Editing and approval of final draft: Zakuan Zainy Deris, Nur Hafiza Muharam

References:

- Rashid Z., Ali U., Sulong A., Rahman R. *Chromobacterium violaceum* infections; a series of case reports in a Malaysian tertiary hospital.*Internet J Infect Dis* 2013;11(1).
- 2. Yang C.-H., LiY.-H. *Chromobacterium violaceum* infection: a clinical review of an important but neglected infection. *J Chin Med Assoc* 2011;**74**(10): p. 435-441.
- Dromigny J.-A., Fall A. L., Diouf S., Perrier-Gros-Claude J.D.*Chromobacterium violaceum*: a case of diarrhea in Senegal. The *Pediatr Infect Dis J* 2002. 21(6): p. 573-574.
- Chen C.-H., Lin L.C., Liu C.E., Young T.G.Chromobacterium violaceum bacteremia: a case report.J Microbiol Immunol Infect.2003. 36(2): p. 141-144.
- Swain B., Sarita O., Kundan K. S., Kirtika P., Subhrajita R. Urinary tract infection by *Chromobacterium violaceum.J Clin Diagn Res.* 2014;8(8): p. DD01.

- Cheong, B., A fatal case of pulmonary *Chromobacterium* violaceum infection in an adult.*Med J Malaysia* 2010;65(2): p. 148-149.
- Kingsley P.V., Leader M., Nagodawithana N.S., Tipre M., Sathiakumar N.. Melioidosis in Malaysia: A Review of Case Reports.*PLoS Negl Trop Dis 2016*;10(12): p. e0005182.
- 8. Kumar M.R. *Chromobacterium violaceum:* a rare bacterium isolated from a wound over the scalp.*Int J App Basic Med Res* 2012;**2**(1): p. 70.
- Sivendra R., Tan S.Pathogenicity of nonpigmented cultures of *Chromobacterium violaceum.J Clin Microbiol* 1977. 5(5): p. 514-516.
- Aldridge K.E., ValainisG.T., SandersC.V., Comparison of the in vitro activity of ciprofloxacin and 24 other antimicrobial agents against clinical strains of *Chromobacterium violaceum.Diagn Microbiol Infect Dis 1988*;10(1): p. 31-39.