Case Reports

Congenital Acinar Dysplasia (CAD): Case Report of an Extremely Rare Cause of Pulmonary Hypoplasia

ABU FOIZ MOHAMMAD MIZANURRAHMAN¹, AHMED AL ZOANI², AAHMED AL AMERI³

Introduction

The primary function of lung is to accomplish exchange of oxygen & carbon dioxide to accommodate the need of aerobic cellular respiration . To accomplish this a large thin alveolar capillary membrane is required.¹Lung development takes place in 5(five) phases like 1. Embryonic phase 2.Pseudoglandular phase 3.Canalicular phase 4. Saccular phase and 5.Alveolar phase.¹

CongenitalAcinar Dysplasia (CAD), an extremely rare form of pulmonary hypoplasia, is a lethal condition characterized by arrest of lung morphogenesis at the end of Pseudoglandular phase leading to non development of acinar structure distal to terminal bronchiole resulting in absence of gas exchange betweenlungs and its circulationTreatment of this condition is limited to supportive care.We are going to describe a case of lethal pulmonary hypoplasia caused by CAD.

Case Report

A 2.44 kg female baby at 36 weeks gestation was delivered by elective repeat lower segment cesarean section, the product of a consanguineous marriage. Mother wasa 30 yrs oldSaudi woman $G_4P_3A_0L_2$ with a history significant for a previous neonatal demise despite aggressive respiratory support including surfactant replacement therapy. Maternal medical and labor history were unremarkable. The infant was non vigorous at birth with a nuchalcord noted, and required positive pressure ventilation. APGAR score was 6 & 8 at1 & 5 minutes respectively. Cord blood gas was P^H 7.27, PCO₂ 41.6, BE -7, HCO₃ 17.2. Initial physical examination demonstrated an appropriate gestational ageinfant with no distress, and was admitted to the well baby nursery.

At 3 hours of age, the infant was noted to be tachypneicand required oxygen prompting admission to NICU.Capillary blood gas from baby showed P^H 7.29, PCO_2 37.3, BE - 7.6, HCO_3 17.7. CXR showed bilateral haziness.

Correspondence: Dr. AFMM Rahman, Specialist Pediatrics & Neonatology, NICU, Abha Maternity and Children Hospital, Abha, KSA. E-mail : drmizan007@hotmail.com

The infant was intubated for progressive hypoxemic respiratory failure and responded to one dose of surfactant, leadingto extubation within 24 hours. The respiratory status deteriorated within 48 hours with CXR (Fig.1) demonstrating bilateral opacities leading to reintubationand mechanical ventilation with additional surfactant administration with partial and

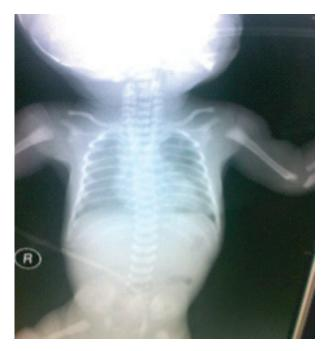

Fig.-1:CXR of Congenital Acinar Dysplasia

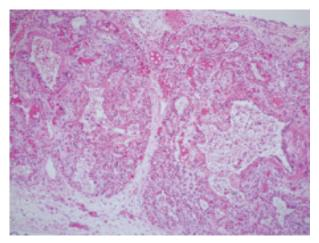

Fig.-2.*Histopathological picture of Congenital Acinar Dysplasia*

^{1.} Specialist Pediatrics & Neonatology, NICU, Abha General Hospital, Abha, KSA.

^{2.} Consultant Neonatology, NICU, Abha General Hospital, Abha, KSA.

Consultant & Head of NICU ,Abha General Hospital, Abha, KSA.

transient responses to each dose. A sepsis work up was performed and broad spectrum antibiotics were initiated. Echocardiogram showed moderate size PDA with no evidence of PPHN.

She was subsequently switched to high frequency oscillatory ventilator on day of life 12 for worsening respiratory failure and required bilateral chest tube placement following the development of pneumomediastinum, pneumopericardium, pneumothorax, and subcutaneous emphysema over the neck and upper chest.

She died following an acute respiratory arrest on the following day unresponsive to resuscitation.

Bilateral lung biopsy which was taken after the death of the baby showed features consistent with CAD. (Fig. 2&3)

مستشفى الملك فيصل النخصصي ومركز الأيحاث King Falsal Specialist Hospital and Research Center KFSHRC_REF	Referral MRN: Requisition #: Patient Name: Saeed, Eida Salem Sex: Female Age: 3 months Referring Client: KFSHRC Reference I Client Address: P.O. Box 3354 MBC# Phone # :Tel: (966-1) 442-4230 Clity: 1 Results To:	10
Surgical Pathology Report		

Case Number: Responsible Pathologist: SP-12-006669 Al-Dayel, Fouad Hassan Collected Date/Time: Received Date/Time: 09-Jul-12 12:00:00 09-Jul-12 12:59:00

-atient History

Referral from Abha General Hospital-Assir Region, MRN 86721. A 4-day-old female baby delivered by CS, looks nearterm (^ weeks gestation), observed to have tachypnea and distress three hours after delivery. Family history of one baby who Genu one year back after six days of life, full term with possibility of surfactant protein B deficiency.

Specimen Submitted

1. RIGHT LUNG BIOPSY 2. LEFT LUNG BIOPSY

Gross Description

 The specimen is received in formalin labeled biopsy of right lung. It consists of two fragmented pieces of wedge like pale tan soft tissue measuring 1 x 1 x 0.3 cm and 1.3 x 1 x 0.3 cm. Bisected and entirely submitted in one cassette.

2. The specimen is received in formalin labeled biopsy of left lung. It consists of two fragmented pieces of pale tan wedge like soft tissue measuring 0.5 x 0.4 x 0.3 cm and 1.1 x 0.8 x 0.4 cm. Bisected and entirely submitted in one cassette.

* Dalao/cc: 10/07/2012 06:21

Diagnosis

IGHT LUNG BIOPSY:

MORPHOLOGY IS CONSISTENT WITH ACINAR DYSPLASIA.

2. LEFT LUNG BIOPSY:

MORPHOLOGY IS CONSISTENT WITH ACINAR DYSPLASIA.

Al-Dayel, Fouad Hassan, Consultant (Electronically signed by) Verified: 08-AUG-2012 15:17 FMO



Printed On : 8/25/2012 10:51:00 AM

Page | of |

Fig.3: Histopathology report of Congenital Acinar Dysplasia

Discussion

Congenital AcinarDysplasia (CAD) isa lethal developmental disorder of the lung and a rare cause of primary pulmonary hypoplasia.Lung development begins early in human gestation (by day 25) and extends well into childhood. The primary goal of lung development is to create a large gas exchange area with a thin air-blood barrier. This is achieved by branching of the airways to form the conducting and proximal respiratory airways and by septation to subdivide the airspaces into alveoli. Development of lung takes place in 5 (five) stages, these are 1. Embryonic phase2.Pseudoglandular phase3. Canalicular phase4. Saccular phase and 5. Alveolar phase.^{1,2}The timing of these stages is not always fixed and considerable overlap may occur between stages.¹

Embryonic phase begins with the development of lung bud on the ventral surface of the foregut just caudal to the laryngotracheal sulcus at 25 days of gestation and extends upto 7 weeks of gestation. The lung bud continue to grow by dividing in a dichotomous fashion giving rise to the conducting airways and five primordial lung lobes (two on the left and three on the right). The pseudoglandular phase extends from 7 to 16 weeks of gestation, resulting in completion of all 16 division of bronchi responsible for gas conduction. The canalicular phase extending from 16 to 28 weeks is responsible for transformation of previable lung to the potentially viable lung that can exchange gas. Three major events takes place during this stage are -a. appearance of acinus, b. epithelial differentiation with the development of potential air-blood barrier, andc. beginning ofsurfactant synthesis withintype II cells.²Acinus is the gas exchange unit of the lung and encompasses a respiratory bronchiole and all of its associated alveolar ducts and alveoli.A terminal bronchiole with all of its associated acinar structures constitutes a *lobule*.¹

The saccular stage encompasses the period of lung development from28 weeks to term. The terminal sac or saccule is the distal airway structure that is elongating, branching and widening until alveolarization is completed, which is initiated from the terminal saccules by the appearance of septae in association with capillaries, elastin fibres, and collagen fibres.²

Alveoli begin to appear at about 32 weeks of gestation, most alveolar development occurs postterm. At the time of birth a term infant has 30% of adult number of alveoli. The lung grows postnatally mainly by an increase in alveolar number, and by 4 years of age the adult number of alveoli a total of between 200 million and 600 millionis formed. The subsequent increase of lung volume and surface area is due to increase in alveolar size.¹⁻³

Factors which may delay or interfere with alveolarization are mechanical ventilation, antenatal and postnatal glucocorticoids, proinflamatory mediators hyperoxia or hypoxia and poor nutrition. WhereasVitaminA (retinoids) and thyroxine stimulate alveolarization.²

Pulmonary hypoplasia can result from primary defects in lung morphogenesis as well as from neurologic diseases associated with decreased fetal breathing movements, derangements of chest wall that restrict fetal breathing movements, renal disorders that compromise amniotic fluid volume and thereby restrict fetal breathing, or space occupying masses that restrict lung growth. Earlier the interference more severe is the pulmonary hypoplasia.¹

In CAD lung development is arrested at the end of Pseudoglandular stage(16 week of gestation). As a result lung is developed upto the level of terminal bronchiole. No structure develops beyond this level. So baby will be delivered with hypoplastic lung with the absence of gas exchanging unit 'acinus', leading to ventilation failure and death.

Diagnosis of pulmonary hypoplasia can be made by (1) Lung to birth weight ratio of $\leq 0.9\%$, and (2) RAC (Radial alveoli count) ≤ 4.1 , which is defined as the number of alveoli cut by a line from the respiratory bronchiolar epithelium to the nearest connective tissue septum.⁶

The incidence of congenital pulmonary hypoplasia is 1 in 1000 live birth; this includes both primary and secondary pulmonary hypoplasia.⁴ But the incidence of pulmonary hypoplasia due to CAD is unknown and seems to be under recognized, because of diagnostic difficulty. From 1986 to 2004 only seven cases have been reported with a definitive diagnosis of CAD. Of those, six were female, and the longest survivorlived for 2months.⁵ Of noteour case is also a female baby. The etiology of CAD is not well understood. A genetic component seems likely, but a definite pattern is not apparent from the small number of documented cases.⁵ From the cases reported so far it appears that females are more affected than males (9:1). So far 3(three) male babies were reported to have this form of pulmonary hypoplasia, one of them delivered in Alhada hospital Taif, K S A.⁸It also appears that acinar dysplasiahas a tendency to recur in families in 40% of cases, suggesting an autosomal recessive pattern of inheritance. There is a case report of identical twins with acinar dysplasia.⁷ CAD is diagnosed by exclusion of all other causes of pulmonary hypoplasia and a summation of clinical, imaging and histopathological findings such as in our case. Without autopsy this condition can be missed very easily because it can't be differentiated clinicallyfrom congenital alveolar dysplasia and alveolar capillary dysplasia. In both of these two conditions development of lung is arrested at the canalicular stage. In congenital alveolar dysplasia there is extreme retardation in alveolar development and in alveolar capillary dysplasia there is capillary misalignment and medial muscular thickening of the small pulmonary arterioles.⁵ Congenital acinar dysplasia should also be differentiated from surfactant protein B deficiency (SP-B deficiency) and type-3 cystic adenomatoid malformation (CAM). Lamellar bodies are absent in infants with surfactant protein B deficiency. The presence of dysplastic lung tissue on histopathology and the presence of lamellar bodies in electron microscopy support the diagnosis of CAD and excludes the diagnosis of SP-B deficiency.⁸ Congenital cystic adenomatoid malformation is due to an overgrowth of terminal bronchioles with cysts of various sizes and nodevelopment of normal alveoli.Cartilage is absent in type 3 CAM and it is a localized lesion and it compresses adjacent unaffected lung tissue while CAD causes generalized lung hypoplasia.8,9

Conclusion

In conclusion hypoxemic respiratory failure in a newborn baby represents a diagnostic and therapeutic challenge. Rare causes of pulmonary hypoplasia including CAD should be considered in the neonate with respiratory failure not responsive to maximum medical therapy. An autopsy is essential to the diagnosis of these causes of hypoxemic respiratory failure.

References

- Guttentag S, Ballard PL, Lung Development: Embryology, Growth, Maturation, and Developmental Biology. In:Taeusch HW, Ballard RA, Gleason CA, editors. Avery's Diseases of the Newborn, 8th ed. Philadelphia, Elsevier. 2005: 601-15.
- Jobe AH, Lung Development and Maturation. In: Martin RJ, Fanaroff AA, Walsh MC, editors. Fanaroff and Martin's Neonatal - Perinatal Medicine, 8th ed. Philadelphia, Mosby Elsevier. 2006: 1069-86.
- Greenough A, Milner A D, Pulmonary disease of the newborn (physiology) In Rennie J M, 5th ed. Rennie and Roberton's Textbook of Neonatology. China, Churchill Livingstone. 2005: 448-68.
- 4. Hsu JS, Lee YS, Lin CH, Li FY, Jeng MJ, Soong WJ et al. Primary congenital pulmonary hypoplasia of a neonate. Journal of the Chinese Medical Association. 2012; 75: 87-90.
- LangenstroerM, Carlan SJ, Fanalan N, Attia S. Congenital AcinarDysplasia : Report of a case and Review of Literature. American Journal of Perinatology Reports. DOI: 10. 1055/s-0032-1329126
- Askenazi SS, Perlman M. Pulmonary hypoplasia: lung weight and radial alveolar count as criteria of diagnosis. Arch Dis Child. 1979; 54: 614-8.
- DeBoer EM, Keene S, Winkler AM, Shehata BM. Identical twins with lethal congenital pulmonary airway malformation type 0 (acinar dysplasia): further evidence of familial tendency, Fetal Pediatrpathol. 2012; 31: 217-24.
- Amin AA, Halabi A, Melaiki T. Acinar Dysplasia, Clinical and Pathological Diagnosis dilemma in Term Infants. Z Geurtshilfe Neonatol. 2006; 210p65. DOI : 10.1055/s- 2006-946155.
- Hansen TN, Corbet A. Anomalies of the Airways, Mediastinum, and Lung Parenchyma In Taeusch HW, Ballard RA, Gleason CA, Avery's Diseases of the Newborn. 8th ed. Philadelphia, Elsevier. 2005: 737 -57.