Medical quiz: images Islam MR^a, Rahman T^b

A 38-year-old lady got admitted with the complaints of sudden, severe, global, dull aching headache with associated bilateral dimness of vision for 5 days. She was anxious with visual acuity 6/60 on both eyes and had bilateral 6th nerve palsy. She had dilated, non-reactive pupil and bilateral relative afferent pupillary

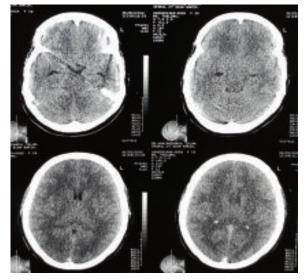



Questions

- 1. What are the abnormal CT brain findings?
- 2. Mention abnormal MRV findings.
- 3. What is the diagnosis?
- 4. Mention 6 important blood tests to evaluate etiology.

Author information

- a. Md. Rashedul Islam, Assistant professor, Neurology, BIRDEM General Hospital, Dhaka, Bangladesh
- b. Tanbin Rahman, Registrar, Medicine, Anwer Khan Modern Medical College Hospital, Dhaka, Bangladesh.

Address of correspondence: Md. Rashedul Islam, Assistant Professor, Neurology, BIRDEM General Hospital, Dhaka, Bangladesh. Email: rashed2k2001@yahoo.com

(BIRDEM Med J 2022; 12(2): 165)

defect. Fundoscopy revealed bilateral papilledema. Deep tendon reflexes were exaggerated on all four limbs with bilateral extensor plantar responses. Other systemic examination was normal. Computed tomography (CT) brain (Figure 1) and magnetic resonance venography (MRV) of brain (Figures 2, 3) are given below.

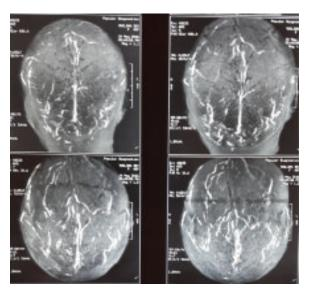

Figure 2

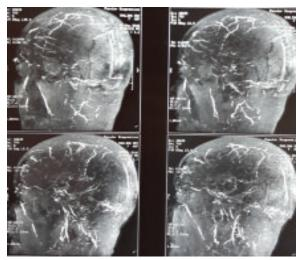

Figure 3