Neurological presentation of COVID-19: experience from a tertiary care hospital of Bangladesh

Islam MR^a, Rahman T^b, Ahmed SM^c, Khan MSH^d, Azad MR^e, Alam D^f, Habib R^g

ABSTRACT

Background: Neurological manifestations of COVID-19 are being recognized day by day although predominant presentation is of respiratory illness. Understanding of impact of the virus on nervous system is important for selection and evolution of treatment now and in the future. The aim of the study was to describe the manifestations of COVID-19 affecting nervous system in a tertiary care hospital of Bangladesh

Methods: This cross-sectional study was carried out in Department of Neurology, Bangladesh Institute of Research and Rehabilitation in Diabetes, Endocrine and Metabolic Disorders (BIRDEM) General Hospital from March, 2020 to October, 2020. Total forty patients who were admitted under neurology department were included in the study. Evidence of SARS-CoV-2 infection was confirmed in all the patients if RT-PCR of respiratory samples (eg, nasal or throat swab) was positive for viral ribonucleic acid (RNA). Clinical syndromes associated with COVID-19 were classified broadly as a cerebrovascular event, altered mental status and peripheral nervous system disorders. Data were collected on the basis of specific clinical case definitions.

Results: Median age of the patients was 58.6 years (range 22–73). Among those, 26 (65%) were male and 14 (35%) were female. Twenty two (55%) of 40 patients presented with cerebrovascular event, of whom 15 (68%) had an ischaemic stroke, 5 (23%) an intracerebral haemorrhage. Two (9%) patients were diagnosed as cerebral venous sinus thrombosis on the basis of clinical presentation and magnetic resonance venography (MRV) finding. Apart from cerebrovascular events, 14 (35%) of 40 patients presented with altered mental status, comprising 9 (64%) patients with unspecified encephalopathy and 5 (36%) patients with encephalitis. Four (10%) patients were diagnosed as peripheral nervous system disorder among those 2 (50%) as Guillain-Barré syndrome (GBS) and 2 (50%) as Bell's palsy. If we analyze the presenting features of the 40 patients, it is found that, 22 (55%) patients presented with headache, 20 (5%) with hemiparesis, 20 (50%) with speech problems, 19 (48%) with altered mental status, 10(25%) with facial asymmetry, 4 (10%) with seizure. Few percentages of patients presented with anosmia (10%), ageusia (5%) and quadriparesis (5%).

Conclusion: Neurological involvement in COVID-19 is one of the major focuses of neurologist now a day. We have found cerebrovascular disese, encephalopathy and peripheral nervous system disorder as presentation of COVID-19 in our study. Prompt recognition of cases and early initiation of therapy will hasten better outcome of the patients. Neurological complications can cause permanent disability that will cost large scale health and economic burden. Further nationwide study is needed to quantify the association and disease burden.

Key words: COVID-19, neurological presentation.

(BIRDEM Med J 2020; 10, COVID Supplement: 33-40)

Author information

- b. Tanbin Rahman, MD Thesis part student (Hematology), Dhaka Medical College, Dhaka, Bangladesh.
- c. Syed Mohaimeen Ahmed, Resident Medical Officer, Department of Neurology, BIRDEM General Hospital, Dhaka, Bangladesh.
- d. Mohammad Sakhawat Hossen Khan, Registrar, Department of Neurology, BIRDEM General Hospital, Dhaka, Bangladesh.
- e. Md. Rihan Azad, Assistant Registrar, Department of Neurology, BIRDEM General Hospital, Dhaka, Bangladesh.
- f. Dilruba Alam, Registrar, Department of Neurology, BIRDEM General Hospital, Dhaka, Bangladesh.
- g. Rumana Habib, Associate professor, Department of Neurology, BIRDEM General Hospital, Dhaka, Bangladesh.

Address of correspondence: Md. Rashedul Islam, Assistant Professor, Department of Neurology, Room-1420, 13th Floor, BIRDEM General Hospital, Shahbag, Dhaka-1000, Dhaka, Bangladesh. Email: rashed2k2001@yahoo.com

Received: November 18, 2020

Revision received: December 1, 2020 Accepted: December 15, 2020

a. Md. Rashedul Islam, Assistant Professor, Department of Neurology, BIRDEM General Hospital, Dhaka, Bangladesh.

INTRODUCTION

Clinicians of Wuhan, China notified World Health Organization (WHO) on 31st December, 2019 about a novel and severe respiratory virus which was named as severe acute respiratory syndrome corona virus 2 (SARS-CoV-2) later on. Disease caused by SARS-CoV-2 is named as Corona Virus Disease 2019 (COVID-19) which is considered as global public health emergency. WHO declared SARS-CoV-2 as a public health emergency on 11th March, 2020. Most of the patients presented with mild symptoms like fever, cough etc and recovered without any specific treatment. Acute respiratory distress syndrome (ARDS), sepsis, cardiac failure, acute renal failure, metabolic derangements have been reported particularly in patients with advanced age and comorbidity.^{1,2,3} Neuropsychiatric and psychiatric manifestations have also been reported in severe cases.⁴ These complications are relatively uncommon, but such patients often affected severely necessitating intensive care admission resulting in poor outcomes.⁵ Initial studies featured that, there were some nonspecific neurological symptoms in COVID-19 like headache, dizziness, myalgia etc. Symptoms like anosmia and dysgeusia published in early case reports were a concern for neurologists.^{6,7,8} There was a Japanese patient who was diagnosed as encephalitis caused by SARS-CoV-2 which was identified in cerebrospinal fluid (CSF).⁹ Later on, there was a case report published on acute necrotizing encephalopathy associated with COVID-19.10 With time, more reported cases of cerebrovascular disease in COVID-19 patients pointed to severe neurological manifestations with SARS-CoV-2.11 Neurological manifestations can occur due to direct viral cytopathy, para-infectious cytokine storm, postinfectious immune-mediated disease or systemic effects of COVID-19. ¹¹ Central nervous system (CNS) presentations are headache, encephalopathy, ischemic stroke, intracerebral hemorrhage, encephalitis and encephalomyelitis, acute myelitis etc. Established peripheral nervous system manifestations are loss of smell/taste sensation, Bell's palsy, Guillain-Barré syndrome (GBS) and its variants. Apart from that, myalgia, myositis and rhabdomyolysis has been reported in different studies.¹²

Globally, upto 12th October 2020, there have been 37,326,080 confirmed cases of COVID-19, including 1,073,973 deaths, reported to WHO. Between 8th March

and 12th October 2020, there were three hundred seventy-nine thousand seven hundred thirty-eight (379,738) COVID-19 confirmed by reverse transcription polymerase chain reaction (RT-PCR), including five thousand five hundred fifty-five (5,555) related deaths (Infection fatality rate 1.46%) in Bangladesh. Bangladesh is the top 16th country with regards to COVID-19 cases in the world and accounts for 1% of the cases in the world.¹³

As COVID-19 cases are increasing in number with time, there are growing concerns for the neurologists regarding some matter of neurological manifestations of SARS-CoV-2. Several studies have already been published in Bangladesh stating neurological manifestations of COVID-19 and clinico-pathological findings of Bangladeshi COVID-19 patients with their clinical outcome.^{14, 15} In this study, we tried to identify the neurological manifestations and complications of patients with COVID-19 attended in a tertiary care hospital of Bangladesh with an aim to update the knowledge of the clinicians and researchers.

METHODS

Study design

It was cross-sectional study.

Study population

This study was carried out in Department of Neurology, Bangladesh Institute of Research and Rehabilitation in Diabetes, Endocrine and Metabolic Disorders (BIRDEM) General Hospital from March, 2020-October, 2020.Forty patients participated in the study. All the patients who were admitted under neurology department and diagnosed as COVID-19 later on were included in the study. Patients were given option to be transferred to designated COVID hospitals and some patients were transferred out.

Evidence of COVID-19

Evidence of SARS-CoV-2 infection was defined as confirmed COVID-19 if RT-PCR of respiratory samples (eg, nasal or throat swab) was positive for viral ribonucleic acid (RNA).

Clinical case definitions

Clinical syndromes associated with COVID-19 were classified broadly as a cerebrovascular event (defined as an acute ischaemic stroke, haemorrhagic stroke, thrombotic vascular event), altered mental status (defined as an acute alteration in personality, behaviour, cognition, or consciousness), peripheral nervous system disorders (defined as involving nerve roots, peripheral nerves, neuromuscular junction, or muscle). Data were collected on the specific clinical case definitions within these broad presentations, as follows: a cerebrovascular event (ischaemic stroke, intracerebral or subarachnoid haemorrhage, cerebral venous sinus thrombosis); altered mental status (encephalopathy, encephalitis—defined as encephalopathy with evidence of inflammation in the CNS [CSF white cell count >5 cells per ìL, protein >0·45 g/dL, or MRI consistent with inflammation], seizures [clinical or electroencephalographic (EEG) evidence] and peripheral nervous system disorder (GBS and other peripheral neuropathy).⁶

RESULTS

Mean age of the patients was 58.6 years (range 22–73). Among those 26 (65%) were male and 14(35%) were female. Data on the sex and age of the patients are reported in the Table I. Age distribution of the study population is described in Figure 1. Number of clinical case according to clinical case definitions has been described in Figure 2. Twenty two (55%) of 40 patients presented with cerebrovascular event, of whom 15 (68%) had an ischaemic stroke, 5 (23%) an intracerebral haemorrhage. A magnetic resonance imaging (MRI) of a patient with ischemic stroke is shown in Figure 3. Two (9%) patients were diagnosed as cerebral venous sinus thrombosis on the basis of clinical presentation and Magnetic resonance venography (MRV) finding. Neuro imaging of a patient with cerebral venous sinus thrombosis is shown in Figure 4. Apart from cerebrovascular events, 14 (35%) of 40 patients presented with altered mental status, comprising 9 (64%) patients with unspecified encephalopathy and 5 (36%) patients with encephalitis. MRI brain of a case of encephalitis is shown in Figure 5. Four (10%) patients were diagnosed as peripheral nervous system disorder among those 2 (50%) as GBS and 2 (50%) as Bell's palsy. Presenting feature of the study population is shown in Table II. If we analyze the presenting features of the 40 patients, it is found that, 22 (55%) patients presented with headache, 20 (5%) with hemiparesis, 20 (50%) with speech problems, 19 (48%) with altered mental status, 10 (25%) with facial asymmetry, 4 (10%) with seizure. Few percentages of patients presented with anosmia (10%), ageusia (5%) and quadriparesis (5%).

Table I Age and sex data of patients (N=40)				
	All cases	Cerebrovascular	Altered mental status	Peripheral nervous
	(n=40)	(n=22)	(n=14)	system involvement (n=4)
Male	26 (65%)	14 (64%)	10 (71%)	2 (50%)
Female	14 (35%)	8 (36%)	4 (29%)	2 (50%)
21-30	5 (13%)	2 (9%)	2 (14%)	1(25%)
31-40	7 (18%)	2 (9%)	3 (21%)	2 (50%)
41-50	8 (20%)	4 (18%)	3 (21%)	1 (25%)
51-60	11 (28%)	9 (41%)	2 (14%)	-
61-70	8 (20%)	4 (18%)	4 (29%)	-
71-80	1 (3%)	1 (5%)	-	-

Table II Presenting neurological feature (N=40)				
Presenting	Headache [22 (55%)]			
symptom	Hemiparesis [20 (50%)]			
	Speech problem [20 (50%)]			
	Altered mental status [19 (48%)]			
	Facial asymmetry [10 (25%)]			
	Seizure [4 (10%)]			
	Anosmia [4 (10%)]			
	Ageusia [2 (5%)]			
	Weakness of all four limbs [2 (5%)]			

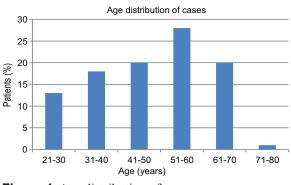

Figure 1 Age distribution of cases

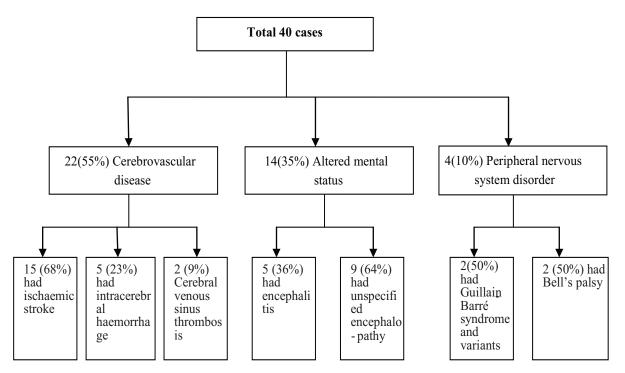

Figure 2 Number of clinical case according to clinical case definitions

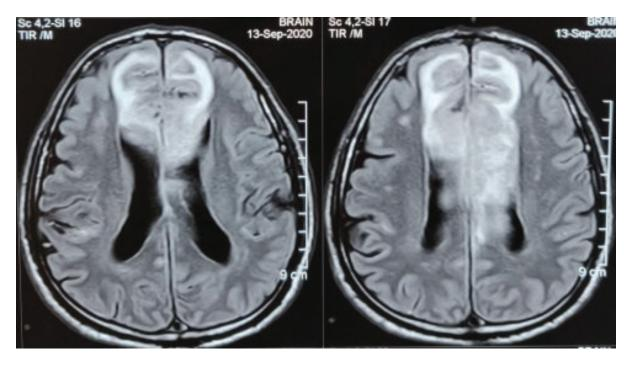

Figure 3 MRI of brain fluid-attenuated inversion recovery (FLAIR) sequence showing bilateral cerebral infarction involving anterior cerebral artery territory

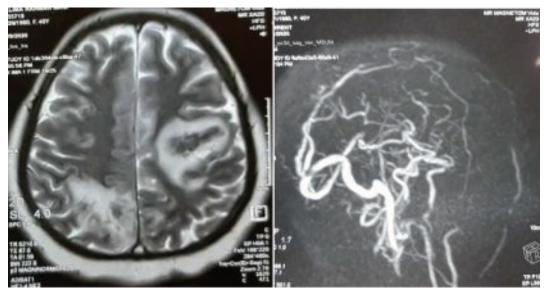

Figure 4 MRI and MRV showing venous infarction and cerebral venous sinus thrombosis

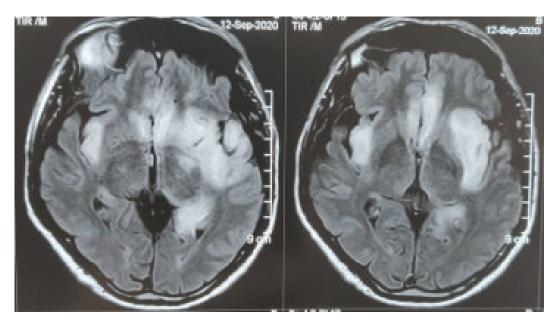

Figure 5 MRI of brain FLAIR sequence showing bilateral hyperintense signal change involving frontotemoral lobes with cerebral edema suggestive of encephalitis

DISCUSSION

We tried to study systematically the neurological presentation of COVID-19 in this study. Evidence is found to see the association with cerebrovascular disease, as well as with other forms of vascular disease. ^{16, 17} Cerebrovascular events are identified as major group in our study. We have found that, 22 (55%) of 40 patients presented with cerebrovascular event. Among

those 22 patients, 15 (68%) had an ischaemic stroke, 5 (23%) an intracerebral haemorrhage. Two (9%) patients were diagnosed as cerebral venous sinus thrombosis. Cerebrovascular events were reported for 13 (6%) of 221 COVID-19 patients in an early study from Wuhan¹⁸ 11 (5%) patients developed ischaemic stroke, one (<1%) had intracerebral haemorrhage, and one (<1%) had cerebral venous sinus thrombosis. Another study from

Italy reported that 43 of 56 SARS-CoV-2 positive patients admitted to their neurology unit had cerebrovascular disease. Among those 35 had ischaemic stroke and three haemorrhagic stroke, and five had transient ischaemic attacks.¹⁹ A study conducted in UK reported that 77 (62%) of 125 patients presented with a cerebrovascular event, of whom 57 (74%) had ischaemic stroke, 9 (12%) had intracerebral haemorrhage, and 1 (1%) had CNS vasculitis.²⁰ Most of the patients described in different studies had known risk factors for cerebrovascular disease, especially hypertension, diabetes, dyslipidaemia, and other vascular disease.^{18,21,22,}Younger stroke patients have also been reported.^{21,22} Blood D-dimer concentration was raised in many patients with COVID-19 which is consistent with a pro-inflammatory, coagulopathic state in the setting of critical illness.^{18,22,23} Immediate anticoagulation with low-molecular-weight heparin has been recommended for patients with, to reduce the risk of thrombotic disease.²³ This may reduce COVID-19associated ischaemic stroke, but the risk of intracranial haemorrhage, especially haemorrhagic transformation of an acute infarct must be considered. Early studies suggest that cerebrovascular disease in COVID-19 might be due to a coagulopathy. SARS-CoV-2 can cause damage to endothelial cells, activating inflammatory and thrombotic pathways.²⁴ Endothelial cell infection or monocyte activation, upregulation of tissue factors, and the release of microparticles, which activate the thrombotic pathway and cause microangiopathy, might occur for SARS-CoV-2 as for other viruses.^{25,26} Thrombocytopenia with elevated D-dimer and Creactive protein in severe COVID-19 and stroke are consistent with a virus-associated microangiopathic process.¹⁸ Endothelial dysfunction can potentially lead to microvascular and macrovascular complications in the brain. Endothelial infection by SARS-CoV-2 with inflammation and apoptosis of endothelial cells has been shown in kidney, heart, bowel, and lung at autopsy, ²⁴ but cerebral vessels have not yet been investigated.

We also identified 14 (35%) of 40 with altered mental status comprising neurological diagnosis like encephalopathy and encephalitis. These 14 patients presented with altered mental status, comprising 9 (64%) patients with unspecified encephalopathy and 5 (36%) patients with encephalitis. A study conducted in United Kingdom described that, 39(31%) of their 125 patients

presented with altered mental status among these 9(23%) patients had unspecified encephalopathy and 7(18%) had evidence of CNS inflammation meeting the clinical case definition for encephalitis.²⁰

Encephalitis is the inflammation of brain parenchyma. Clinical evidence of brain inflammation is obtained by CSF pleocytosis, neuroimaging abnormalities or changes in EEG. We diagnosed our encephalitis cases on the basis of CSF findings and MRI of brain abnormalities. No specific treatment exists for SARS-CoV-2 encephalitis. We treated our patients with high dose steroids and antiviral therapy. Like other forms of encephalitis, burning question arises concerning the relative contributions of viral damage and host inflammatory response, and whether corticosteroids might be useful. Encephalopathy is a pathobiological process in the brain that usually develops over hours to days and can manifest as changed personality, behavior, cognition, or consciousness (including clinical presentations of delirium or coma).²⁷ Various factors are considered in patients with encephalopathy and COVID-19 which includes hypoxia, drugs, metabolic abnormalities etc.²³A study from Wuhan, China described impaired consciousness in 16(7%) of their studied 214 patients.²⁸ In a French series of intensive care patients with COVID-19 had neurological complications including 40(69%) with encephalopathy. MRI of their 13 patients showed leptomeningeal enhancement.²⁹ Acute disseminated encephalomyelitis is a demyelination disease of central nervous system, typically occurring weeks after an infection or vaccination, usually presents with focal neurological symptoms, often with encephalopathy.³⁰ Two case reports were described in women with acute disseminated encephalomyelitis and SARS-CoV-2 detected.31,32

In our study, 4(10%) patients were diagnosed as peripheral nervous system disorder among those 2(50%) as GBS and 2(50%) as Bell's palsy. A study done in UK described 6(5%) of their patient presented as peripheral nervous system disorder among those 4(67%) patients were diagnosed as GBS and variants, 2(33%) as other peripheral nervous system disorder.²⁰ GBS is an acute polyradiculopathy which is characterised by rapidly progressive, symmetrical limb weakness, areflexia, sensory symptoms and facial weakness in some cases. Bell's palsy was found in patients with COVID-19 in some studies done in China.³³ In our study, 22(55%) patients presented with headache, 20 (5%) with hemiparesis, 20 (50%) with speech problems, 19 (48%) with altered mental status, 10 (25%) with facial asymmetry, 4 (10%) with seizure. Few percentages of patients presented with anosmia (10%), ageusia (5%)and quadriparesis (5%). A study conducted in National institute of Neuroscience described 30 (56.60%) of their patients presented with hemiplegia, 7 (13.20%) with altered mental state, 2 (3.77%) had quadriparesis, 1 (1.88%) had paraparesis and 1 (1.88%) patient presented with seizure.³⁴ Several reports have described seizures especially in children with SARS-CoV-2 infection. In one series of 168 children hospitalised with COVID-19. seizures were described for five (3%) children, of whom three had pre-existing epilepsy.³⁴ Anosmia) and ageusia have been considered as symptoms of COVID-19. A study of 259 patients²² including 68 who were positive for SARS-CoV-2, found that abnormal smell and taste were both strongly associated with COVID-19. Olfactory dysfunction was reported for 357 (86%) of 417 COVID-19 patients; 342 (82%) reported gustatory disorders in a European study.³⁵

Confirmation of the link between COVID-19 neurological complications will require detailed prospective longitudinal studies. Systematic participant evaluation, comparison with appropriate control group will be needed to understand this association. Altered mental status is a common problem in hospitalized patients with severe infection especially in ICU setting. This problem is particularly important for elder group. Exclusion of iatrogenic factors particularly sedatives, anti psychotics should be considered as factor for future studies.

Our study represents a group of patients who attended OPD of neurology department and also hospitalized patients with neurological complications associated with COVID-19. Larger scale prospective studies will identify broader cohort of COVID-19 patients and estimate the prevalence of these complications and identify patients at risk. Community studies will identify high risk patients more thoroughly although widespread serological testing will be required for that. This study will provide valuable information that is urgently needed by the clinicians, researchers to formulate policy and management plans for COVID-19 patients.

Conclusion

Central and peripheral neurological association of COVID-19 is one of the major focuses of recent studies. Further case-control studies will be needed to establish whether this association is causal or coincidental. It is expected that, the overall number of neurological disorders associated with COVID-19 will be larger day by day in this current pandemic situation. Complications particularly stroke and encephalitis can cause long term disability to the patients that had potential to have large heath and economic burden. Large scale clinical and epidemiological studies are needed to quantify these associations and disease burden.

Authors' contributions: MRI drafted the protocol, collected data, did literature search and drafted the manuscript. TR performed the literature search and did statistical analysis. SMA, MSHK, MRA, DA collected data. RH helped in preparation of manuscript and did literature search. All authors read and approved the final manuscript.

Conflict of interest: Nothing to declare.

REFERENCES

- Guan WJ, Ni ZY, Hu Y, Liang WH, Ou CQ, He JX, et al. Clinical characteristics of coronavirus disease 2019 in China. N Engl J Med 2020 Feb; 382 (18):1708–20.
- Huang C, Wang Y, Li X, Ren L, Zhao J, Hu Y, et al. Clinical features of patients infected with 2019 novel coronavirus in Wuhan, China. Lancet 2020; 395(10223):497–506.
- Bhatraju PK, Ghassemieh BJ, Nichols M, Kim R, Jerome KR, Nalla AK, et al. Covid-19 in Critically Ill Patients in the Seattle Region—Case series. N Engl J Med 2020 May; 382(21):2012–22.
- Goenka A, Michael BD, Ledger E, Hart I, Absoud M, Chow G, et al. Neurological manifestations of influenza infection in children and adults: results of a National British Surveillance Study. Clin Infect Dis 2014 Mar; 58(6): 775–84.
- Rogers JP, Chesney E, Oliver D, Pollak TA, McGuire P, Fusar-Poli P et al. Psychiatric and neuropsychiatric presentations associated with severe coronavirus infection: a systematic review and metaanalysis with comparison to the COVID19 pandemic. Lancet Psychiatry 2020; published online May 18. https://doi.org/10.1016/S22150366(20)302030.
- Mao L, Jin H, Wang M, Hu Y, Chen S, He Q et al. Neurologic manifestations of hospitalized patients with coronavirus disease 2019 in Wuhan, China. JAMA Neurol 2020; 77(6):683-90.
- Lechien JR, ChiesaEstomba CM, De Siati DR, Horoi M, Bon SDL, Rodriguez A et al. Olfactory and gustatory dysfunctions

as a clinical presentation of mild-to-moderate forms of the coronavirus disease (COVID-19): a multicenter European study. Eur Arch Otorhinolaryngol 2020; 277:2251-61.

- Giacomelli A, Pezzati L, Conti F, Bernacchia D, Siano M, Oreni L et al. Self-reported Olfactory and Taste Disorders in Patients with Severe Acute Coronavirus 2 Infection: A Cross-sectional Study. Clin Infect Dis 2020 Jul; 71(15): 889-90.
- Moriguchi T, Harii N, Goto J, Harada D, Sugawara H, Takamino J et al. A first case of meningitis/encephalitis associated with SARS-Coronavirus-2. Int J Infect Dis 2020; 94: 55–8.
- Poyiadji N, Shahin G, Noujaim D, Stone M, Patel S, Griffith B. COVID-19-associated acute hemorrhagic necrotizing encephalopathy: CT and MRI features. Radiology 2020; published online March 31. https://doi.org/10.1148/ radiol.2020201187.
- Ellul MA, Benjamin L, Singh B, Lant S, Michael BD, Easton A, et al. Neurological associations of COVID-19. Lancet Neurol 2020; 19(9): 767–83.
- Nepal G, Rehrig JH, Shrestha GS, Shing YK, Yadav JK, Ojha R et al. Neurological manifestations of COVID-19: a systematic review. Crit Care 2020 Jul 13; 24(1):421.
- https://www.who.int/bangladesh/emergencies/coronavirusdisease-(covid-19)-update/
- Hussain ME, Hoque MA, Alam MB, Yusuf MA, Chowdhury RN, Mohammad QD. Neurological Manifestations of COVID-19 patients: An Updated Review and Observations of COVID Patients in the National Institute of Neurosciences and Hospital, Dhaka, Bangladesh. Journal of Bang Coll of Phys and Surg 2020 Jul; 38: 122-32.
- Ahmed N, Islam MA, Kabir MA, Rahman MH, Sadat SMA. Clinico-Pathological Findings of Bangladeshi COVID-19 Patients with their Clinical Outcome: Study of a Cohort of 201 Cases. Journal of Bang Coll of Phys and Surg 2020 Jul; 38:37-42.
- Solomon T, Michael BD, Smith PE, Sanderson F, Davies NWS, Hart IJ et al. Management of suspected viral encephalitis in adults—Association of British Neurologists and British Infection Association National Guidelines. J Infect 2012; 64: 347–73.
- Giannis D, Ziogas IA, Gianni P. Coagulation disorders in coronavirus infected patients: COVID19, SARS CoV1, MERS CoV and lessons from the past. J Clin Virol 2020; 127: 104362.
- Li Y, Wang M, Zhou Y, Chang J, Xian Y, Mao L et al. Acute cerebrovascular disease following COVID-19: a single center, retrospective, observational study. 2020. https://media.tghn .org/medialibrary/2020/06/Li_2020_Preprint_Acute_ cerebrovascular_disease_COVID19.pdf (preprint).
- Benussi A, Pilotto A, Premi E, Libri I, Giunta M, Agosti C et al. Clinical characteristics and outcomes of inpatients with

neurologic disease and COVID-19 in Brescia, Lombardy, Italy. Neurology 2020; published online May 22. https:// doi.org.10.1212/WNL.00000000009848.

- Varatharaj A, Thomas N, Ellul MA, Davies NWS, Pollak TA, Tenorio EL et al. Neurological and neuropsychiatric complications of COVID-19 in 153 patients: a UK-wide surveillance study. Lancet Psychiatry 2020; 7: 875–82.
- Morassi M, Bagatto D, Cobelli M, Agostini SD, Gigli GL, Bnà C et al. Stroke in patients with SARS-CoV-2 infection: case series. J Neurol 2020; published online May 20. https:// doi.org.10.1007/s00415-020-09885-2.
- Oxley TJ, Mocco J, Majidi S, Kellner CP, Shoirah H, Singh IP et al. Large-vessel stroke as a presenting feature of Covid-19 in the young. N Engl J Med 2020; 382: e60.
- Thachil J, Tang N, Gando S, Falanga A, Cattaneo M, Levi M et al. ISTH interim guidance on recognition and management of coagulopathy in COVID-19. J Thromb Haemost 2020; 18: 1023–6.
- Varga Z, Flammer AJ, Steiger P, Haberecker M, Andermatt R, Zinkernagel AS et al. Endothelial cell infection and endotheliitis in COVID-19. Lancet 2020; 395: 1417–8.
- Silva RLD. Viral-associated thrombotic microangiopathies. Hematol Oncol Stem Cell Ther 2011; 4: 51–9.
- Brisse E, Wouters CH, Andrei G, Matthys P. How viruses contribute to the pathogenesis of hemophagocytic lymphohistiocytosis. Front Immunol 2017; 8: 1102.
- Slooter AJ, Otte WM, Devlin JW, Arora RC, Bleck TP, Claassen J et al. Updated nomenclature of delirium and acute encephalopathy: statement of ten Societies. Intensive Care Med 2020; 46: 1020–2.
- Helms J, Kremer S, Merdji H, Clere-Jehl R, Schenck M, Kummerlen C et al. Neurologic features in severe SARS-CoV-2 infection. N Engl J Med 2020; 382: 2268–70.
- Mao L, Jin H, Wang M, Hu Y, Chen S, He Q et al. Neurologic manifestations of hospitalized patients with coronavirus disease 2019 in Wuhan, China. JAMA Neurol 2020; published online April 10. https://doi.org.10.1001/jamaneurol. 2020.1127.
- Pohl D, Alper G, Van Haren K, Kornberg AJ, Lucchinetti CF, Tenembaum S et al. Acute disseminated encephalomyelitis. Neurology 2016; 87 (9 suppl 2): S38–45.
- Zanin L, Saraceno G, Panciani PP, Renisi G, Signorini L, Migliorati K et al. SARS-CoV-2 can induce brain and spine demyelinating lesions. Acta Neurochir (Wien) 2020; published online May 4. https://doi.org.10.1007/s00701-020-04374-x.
- Zhang T, Rodricks MB, Hirsh E. COVID-19-associated acute disseminated encephalomyelitis: a case report. medRxiv 2020. https://doi.org.2020.04.16.20068148 (preprint).
- Wan Y, Cao S, Fang Q, Wang M, Huang Y. Coronavirus disease 2019 complicated with Bell's palsy: a case report, 16 April 2020, PREPRINT (Version 1) available at Research Square [https://doi.org/10.21203/rs.3.rs-23216/v1]
- Garazzino S, Montagnani C, Donà D, Meini A, Felici E, Vergine G et al. Multicentre Italian study of SARS-CoV-2 infection in children and adolescents, preliminary data as at 10 April 2020. Euro Surveill 2020; 25: 2000600.
- Bénézit F, Le Turnier P, Declerck C, Paillé C, Revest M, Dubée V et al. Utility of hyposmia and hypogeusia for the diagnosis of COVID-19. Lancet Infect Dis 2020; published online April 15. https://dx.doi.org/10.1016/S1473-3099 (20)30297-8.