Medical Quiz: Images

Islam MR^a, Rahman T^b

3. What should be the next investigation?

A 50 years old diabetic, hypertensive male got admitted with fever & altered level of consciousness, which was sudden on onset associated with irrelevant talking, aggressive behavior. He had convulsion for 3 times associated with tongue bite, urinary incontinence. On examination, he was anxious, confused, anemic. He had bilateral NPDR, GCS was 11/15, diminished deep tendon reflexes with right sided extensor plantar response. There were no signs of meningeal irritation. Other systemic examination was normal. This is the MRI of brain (Fig A, B,C)

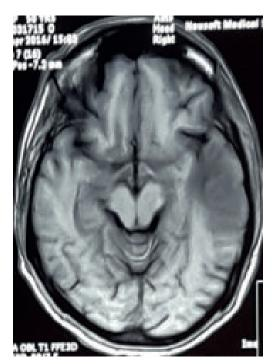

Fig-A

- Dr Md Rashedul Islam, FCPS (Medicine), MRCP (UK), FACP (USA). Assistant Professor, Neurology, BIRDEM General Hospital, Shahbag, Dhaka, Bangladesh
- Dr Tanbin Rahman, MBBS, MRCP(UK), Registrar, Greenlife Medical College, Dhaka Bangladesh

Address of correspondence: Dr Md Rashedul Islam, FCPS (Medicine), MRCP (UK), FACP (USA). Assistant Professor, Neurology, BIRDEM General Hospital, Shahbag, Dhaka, Bangladesh.

Received: November 22, 2017 Accepted: February 28, 2018

(BIRDEM Med J 2018; 8(2): 187)

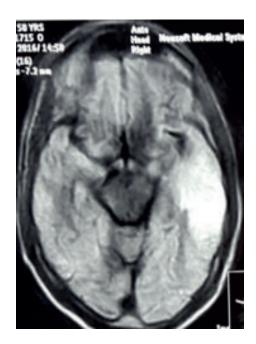



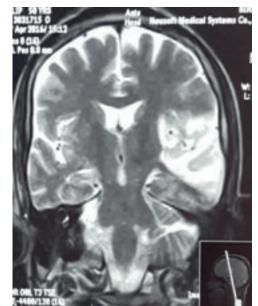

Fig.-C

- 1. What are the findings on MRI of brain?
- 2. What is the most likely diagnosis?