Retinopathy of Prematurity - Are We Prepared to Face the Third Epidemic?

SHAHEEN AKTER¹, MAHFUZA SHIRIN², M MONIR HOSSAIN³

Introduction

Retinopathy of prematurity (ROP) is a disease in which retinal blood vessels of very sick premature infants fail to grow and develop normally, sometimes resulting in visual impairment and blindness¹. The proportion of blindness as a result of ROP varies greatly among countries^{2,3} being influenced both by levels of neonatal care (in terms of availability, access, and neonatal outcomes) and by the availability of effective screening and treatment programs⁴. Though ROP has been thought to be a cause of blindness in developed countries it has emerged as a problem in developing countries as well, along with the increased survival of younger and smaller infants⁵. Based on various screening guidelines, the incidence of ROP worldwide is reported to be 10-65.8%⁶.

Risk factors and Pathophysiology

Since the link between supplemental oxygen and ROP was established⁷, there has been intensive research into the role of oxygen in the pathogenesis of this condition. ROP begins to develop between 32 and 34 weeks after conception, regardless of gestational age at delivery⁸, and has two distinct phases. During the acute first phase, the normal vasculogenesis of the retina is disturbed by the relative hyperoxia of the extrauterine environment. This causes vaso-obliteration and non-vascularisation of some areas of the anterior retina⁹. The subsequent hypoxia causes a second chronic phase, characterized by the proliferation of vascular and glial cells, arteriovenous shunt formation, occasionally leading to involution or permanent cicatrical changes and visual impairment¹⁰⁻¹².

Other than low birth weight, low gestational age, and supplemental oxygen therapy following delivery¹³⁻¹⁵ several recent studies have suggested a

- 1. Student in FCPS (Neonatology), Bangladesh Institute of Child Health
- Assistant Professor, Division of Neonatology and Neonatal Intensive Care, Bangladesh Institute of Child Health and Dhaka Shishu Hospital
- Associate Professor, Division of Neonatology and Neonatal Intensive care, Bangladesh Institute of Child Health and Dhaka Shishu Hospital

Correspondence: Dr. Shaheen Akter

multifactorial basis for ROP development. These risk factors include apnoea treated by bag and musk ventilation, sepsis, prolonged parenteral nutrition, repeated blood transfusion, hypoxaemia, hypercarbia and hypocarbia¹⁶. Ventilator hours, xanthine administration, maternal bleeding and multiple birth were significant risk factors of ROP¹⁷. Several indirect evidence suggest the role of a genetic component in the pathogenesis of ROP¹⁸. The incidence of ROP is more frequent in white infants than in black infants and in male infants than in female infants¹⁸.

Diagnosis¹⁹

Following pupillary dilation using mydriatics, the retina is examined using indirect ophthalmoscope. An expert opthalmologist can perform the examination without difficulty. The peripheral portions of the retina are pushed into view using scleral depresion. Examination of the retina of a premature infant is performed to determine how far the retinal blood vessels have grown (the zone), and whether or not the vessels are growing flat along the wall of the eye (the stage).

Zones of retinopathy : The zones are centered on the optic nerve (Fig.-1)

- Zone I is the posterior zone of the retina, defined as the circle with a radius extending from the optic nerve to double the distance to the macula.
- Zone II is an annulus with the inner border defined by zone I and the outer border difined by the radius defined as the distance from the optic nerve to the nasal ora serrata.
- Zone III is the residual temporal crescent of the retina.

The Stages of retinopathy describe the ophthalmoscopic findings at the junction between the vascularized and avascular ratina.

- Stage 1 is a faint demarction line.
- Stage 2 is an elevated ridge.
- Stage 3 is extraretinal fibrovascular tissue.
- Stage 4 is sub-total retinal detachment.
- Stage 5 is total retinal detachment.

Plus disease is the dilation and tortuosity of the posterior retinal blood vessels.

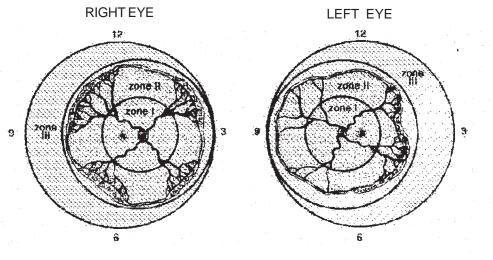

Fig.-1 : Zones of ROP

Retinal examination is generally recommended for patients bron at 30-34 weeks gestation, with birthweight 1500 grams or less, or at the discretion of the treating neonatoligist. The initial examination is usually performed at 4-6 weeks of life, and then repeat every 1-3 weeks until vascularization is complete (or until disease progression mandates treatment). Persence of at least stage 3 disease with plus disease in zones I or zone II or zone III is the indication for treatment.

Treatment

Early identification is the most important prerequisite for an effective treatment. Commonest and proven treatments for ROP are laser therapy or cryotherapy²⁰. Laser therapy "burns away" the periphery of the retina, which has no normal blood vessels. With cryotherapy, physicians use an instrument that generates freezing temperatures to briefly touch spots on the surface of the eye that overlie the periphery of the retina. Both laser treatment and cryotherapy destroy the peripheral areas of the retina, slowing or reversing the abnormal growth of blood vessels. Scleral buckling surgery and/ or vitrectomy is usually performed for stages 4 and 5^{20} .

First and Second epidemic of ROP

In developed countries, ROP has been recognised by two notable epidemics over the past 60 years¹⁸. Severe ROP (initially termed "retrolental fibroplasia" or RLF) was first described during an epidemic of the disease in the 1940s²¹. In 1951, Campbell suggested that the

toxic effects of uncontrolled supplemental oxygen to newborns were responsible for the epidemic²¹. This epidemic ceased following controlled oxygen administration.

During the late 1970s and 1980s, reports emerged of a second epidemic of ROP similar in size to the first despite the careful monitoring of oxygen delivery to neonates since the 1950s²². It was concluded that this epidemic was due to increased survival rates of very low birth weight premature infants weighing 750-999 g and not to new iatrogenic factors. Survival rates for premature infants less than 27 weeks' gestation continued to improve in the 1990s and, while some studies showed greater occurrence of more severe ROP²³.

Incidence is increasing in developing countriesthe third epidemic

A current concern is that a third epidemic of ROP is emerging²². In Sri Lanka and in Lithuania reports of ROP have only recently been documented^{2,24}. In Thailand and the Philippines, ROP is not reported in rural areas but causes 15% of visual loss in the cities where better medical facilities are available²⁵. It is predicted that as the survival of increasingly premature infants improves in developing countries, the overall numbers of children with ROP will increase². In our country neonatal intensive care services are being progressively improved in large cities. So, more infants are likely to develop ROP²⁶. Sporadic opthalmogical examination for ROP revealed a good number of cases (unpublished data). What can we do to Prevent the 3rd epidemic?

The first and foremost necessity is to increase the awareness among pediatrician, neonatologists as well as opthalmologists. Neonatologists play a central role in ensuring the timely identification of ROP. Unitspecific criteria with respect to birth weight and gestational age for examination for ROP should be established for each NICU by consultation and agreement between neonatology and ophthalmology services¹⁹. Neonatologists are responsible for ensuring that infants at risk for ROP and receive timely examinations. Neonatologists should (1) ensure the availability of any needed follow-up eye care after transfer or discharge, (2) discuss the need for these services with the next pediatrician or the family, and (3) arrange the follow-up eye care before transfer or discharge¹⁴. With this in mind, it might seem that ROP screening and detection would be simple. But the present situation is far away from this asumption. To begin, advanced ROP can occur in a distribution of time extending from as early as 31 weeks' gestational age to as late as many weeks after the expected due date (40 weeks). The infants need a long term follow up. The parents who recovered the nightmare of a long hospital stay refuse to come back to the hospital. Again, the infants are discharged back to home; not to any pediatrician. Even if the infant seek medical attention, are visited by physician who are less familiar with ROP or with the infant's ROP status. After some children are discharged, even with careful follow-up instructions, they fail to attend outpatient visits. Since prematurity is often a condition of lower socioeconomic status, the afflicted may have more difficulty gaining access to necessary health care.

Even when infants remain in a tertiary care facility during their ROP-vulnerable period, there are important obstacles to timely management of the disease. One of these obstacles is the timing and frequency of ROP examinations. The other is availability of ophthalmologist and logistic support. These problems should also be solved.

Conclusion

Although ROP has been recognized as an important cause of blindness in developed countries for many years, it is now becoming more frequently in developing countries². The World Health Organization's Vision 2020 programme⁵ targets ROP as an "avoidable disease" requiring early detection and treatment to prevent blindness and the inherent

costs to the individual and the community. As a lower cost option for developing countries screening only infants under 1200 g may be more cost effective²⁷. Current treatment options are expensive and can have potentially serious complications²⁰; thus prevention is still the best strategy available at present to avoid blindness caused by ROP. However, in the short term, improved awareness on the part of pediatrician as well as opthalmologists, implementation of a screening protocol and treatment programs at Government level are likely to be most effective measure in reducing blindness caused by ROP in developing countries.

References

- Early treatment for retinopathy of prematurity cooperative group. The incidence and course of retinopathy of prematurity: findings from the early treatment for retinopathy of prematurity study. Pediatrics 2005; 116: 15-23.
- Gilbert C, Rahi J, Eckstein M, O'Sullivan J, Foster A. Retinopathy of prematurity in middle-income countries. Lancet 1997; 350: 12-14.
- United Nations Development Programme (UNDP). Human Development Report, 2004. Oxford, United Kingdom: Oxford University Press; 2004.
- Clare G, Alistair Fi, Luz G, Graham Q, Renato S, Patricia V. Characteristics of infants with severe retinopathy of prematurity in countries with low, moderate, and high levels of development: implications for screening programs. Pediatrics 2005; 115 : e518-e525.
- Gilbert C, Foster A. Childhood blindness in the context of vision 2020 - the right to sight. Bulletin of the World Health Organization 2001; 79: 227-32.
- McNamara JA, Moreno R, Tasman WS. Retinopathy of prematurity. In: Tasman WS, Jaeger EA, editors. Duane's Clinical Ophthalmology. Vol. 3. Philadelphia: Lippincott-Raven; 1997. P. 1-18.
- 7. Campbell K. Intensive oxygen therapy as a possible cause of retrolental fibroplasia: a clinical approach. Med J Aust 1951; 2: 48-50.
- Flynn JT. The premature retina: a model for the in vivo study of molecular genetics? Eye 1992; 6: 161-65.

- Kushner BJ, Essner D, Cohen IJ. Retrolental fibroplasia. IL Pathologic correlation. Arch Ophthalmol 1977; 95: 29-38.
- 10. Chan-Ling T, Tout S, Hollander H. Vascular changes and their mechanisms in the feline model of retinopathy of prematurity. Invest Ophthahnol Vis Sci 1992; 33 : 2128-47.
- Chan-Ling T, Gock B, Stone J. The effect of oxygen on vasoformative cell division. Evidence that 'physiological hypoxia' is the stimulus for normal retinal vasculogenesis. Invest Ophthalmol Vis Sci 1995; 36:1201-14.
- McLeod DS, Brownstein R, Lutty GA. Vasoobliteration in the canine model of oxygeninduced retinopathy. Invest Ophthalmol Vis Sci 1996; 37: 300-11.
- Leo SW, Cheong PYY. Incidence of retinopathy of prematurity in Singapore. Singapore Med J 1997; 38: 54-57.
- Arroe M, Peitersen B. Retinopathy of prematurity: review of a seven-year period in a Danish neonatal intensive care unit. Acta Paediatr 1994; 83: 501-05.
- Seiberth V, Linderkamp O. Risk factors in retinopathy of prematurity. A multivariate statistical analysis. Ophthalmologi 2000; 214: 131-35.
- Bassiouny MR. Risk factors associated with retinopathy of prematurity: A study from Oman. J Trop Pediatr 1996; 42: 355-58.
- 17. Hammer ME, Mullen PW, Ferguson JG. Logistic analysis of risk factors in acute retinopathy of prematurity. Am J Ophthalmol 1986; 102: 19.
- Wheatley CM, Dickinson JL, Mackey DA, Craig JE, Sale MM, Retinopathy of prematurity: recent advances in our understanding. Arc Dis Child Fetal and Neonatal Ed 2002; 87: F78-F82.

- Section on Ophthalmology American Academy of Pediatrics, American Academy of Ophthalmology, American Association for Pediatric Ophthalmology and Strabismus. Screening examination of premature infants for retinopathy of prematurity. Pediatrics 2006; 117: 572-76.
- Hunter GH, Mukai SH, Hirose T. Advanced Retinopathy of Prematurity. In. Daniel MA, Freidrick A, Dimitri TA, Evangelos S, editors. Principals and Practices of Opthalmology. 2nd ed. Philadelphia: WB Saunder Company; 2000. P. 1936-44.
- 21. Campbell K. Intensive oxygen therapy as a possible cause of retrolental fibroplasia: a clinical approach. Med J Aust 1951; 2: 48-50.
- 22. Gibson DL, Sheps SB, Schechter MT. Retinopathy of Prematurity: a new epidemic? Pediatrics 1989; 83: 486-92.
- Valentine PH, Jackson JC, Kalina RE. Increased survival of low birth weight infants: impact on the incidence of retinopathy of prematurity. Pediatrics 1989; 84: 442-45.
- Weerakoon IK, Fonseka C. Retinopathy of prematurity in Sri Lanka. Ceylon Med J 1998; 43: 194-95.
- Gilbert C, Foster A. Causes of blindness in children attending for schools for the blind in Thailand and the Philippines. A comparison between urban and rural blind school populations. Int Ophthalmol 1993;17: 229-34.
- Muhit MA, Shah SP, Gilbert C, Foster A. Causes of severe visual impairment and blindness in Bangladesh: a study of 1935 children. British J Ophthalmol 2005; 91: 1000-04.
- 27. William VG. Screening for Retinopathy of Prematurity -The Promise of New Approaches. Arch Ophthalmol 2006; 124: 1775-76.